KONJONKTİVA HASTALIKLARI

DOÇ. DR. ŞENGÜL ÖZDEK



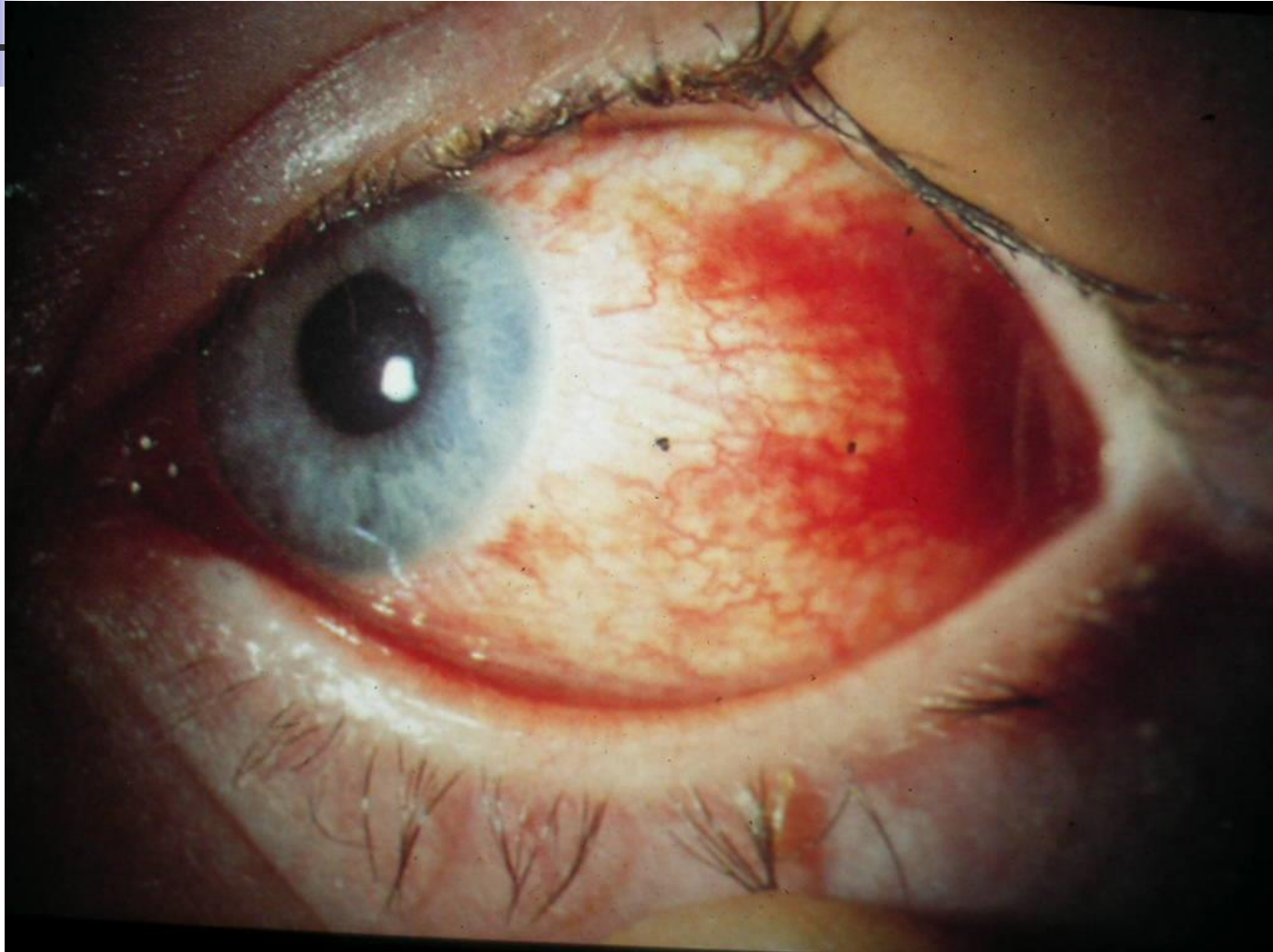

KONJONKTIVAL HİPEREMİ



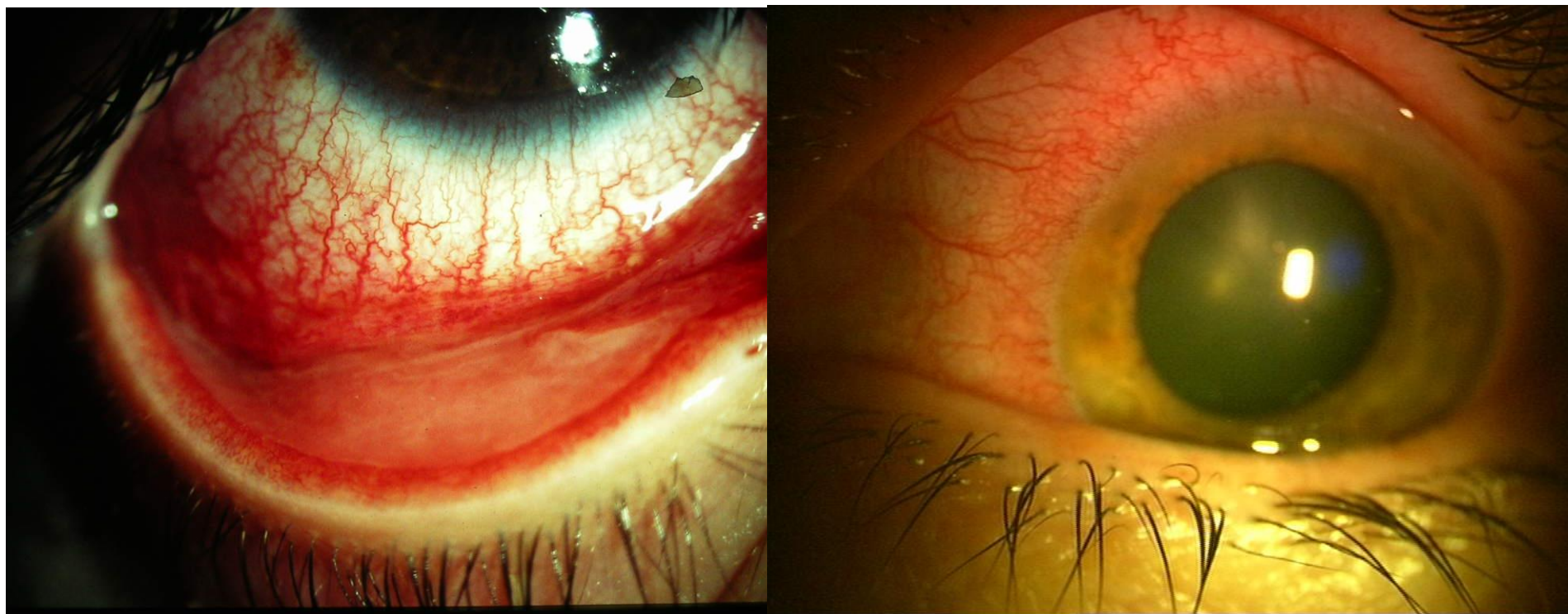

SEKRESYON



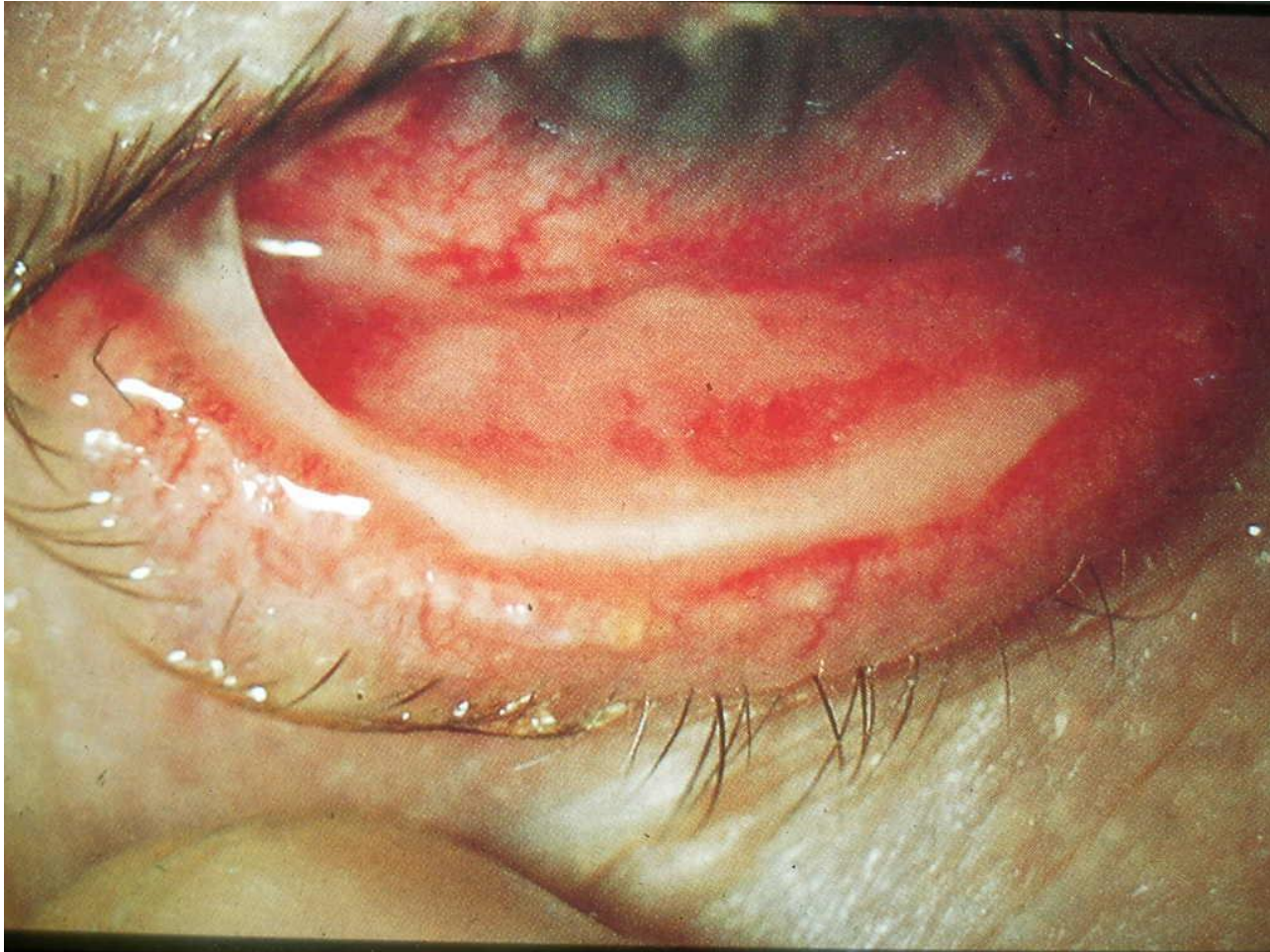

MEMBRANLAR



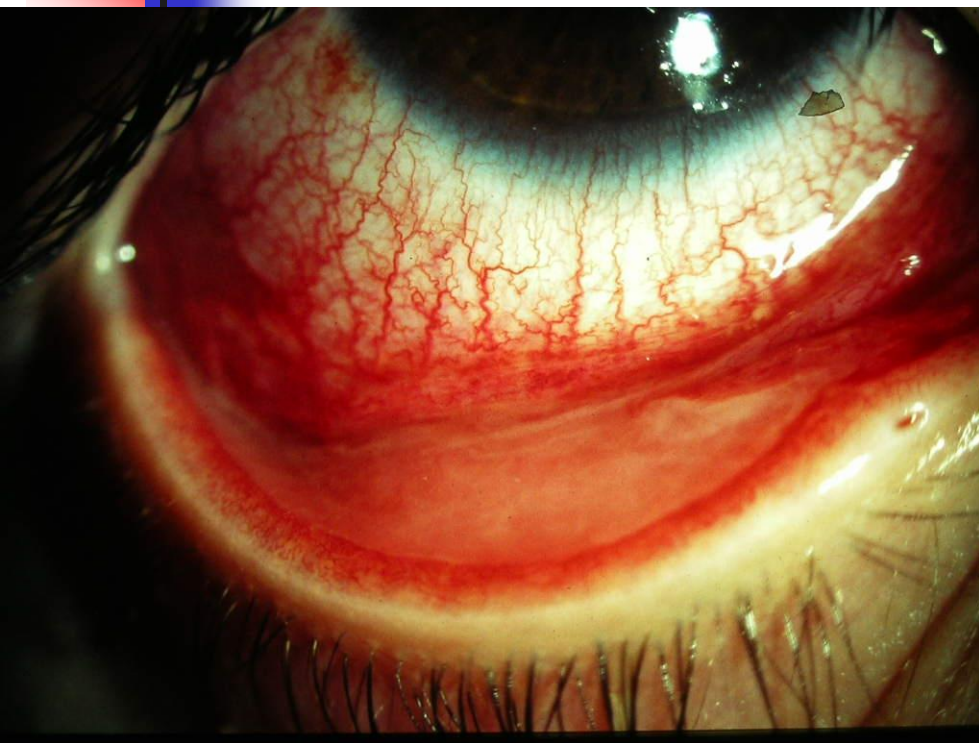

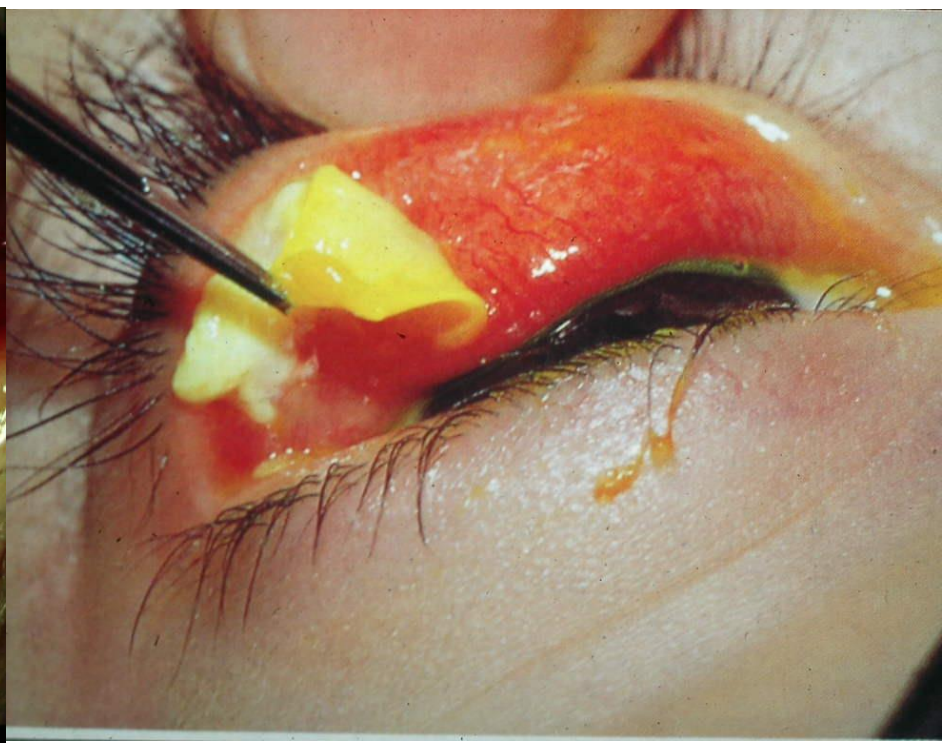

KEMOZİS

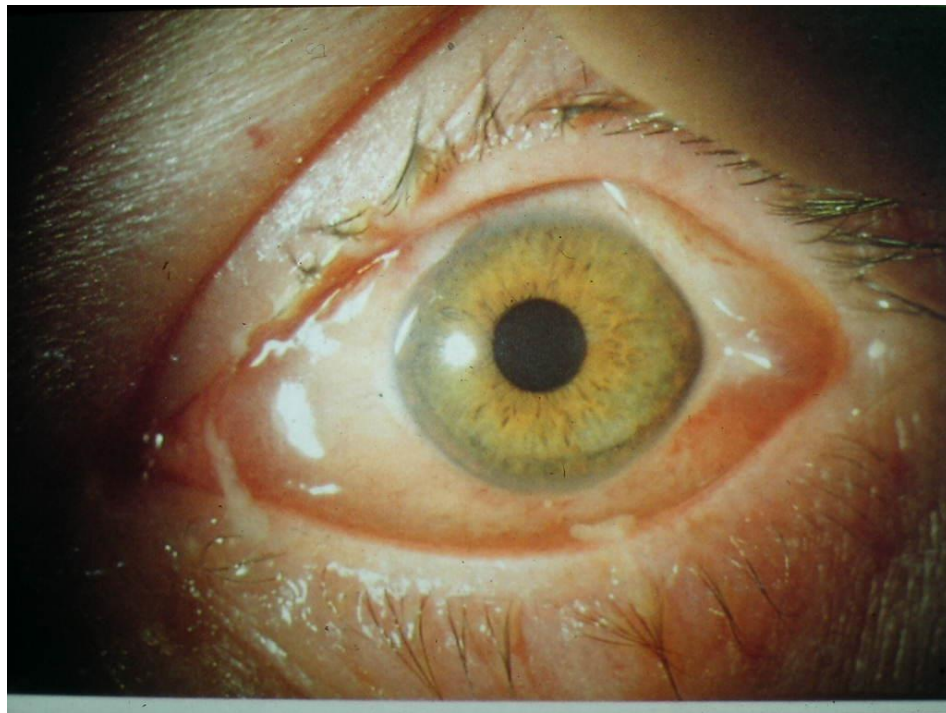

FOLİKÜLER REAKSİYON

- Viral konj.
- Klamidyal konj.
- Medika mentoza



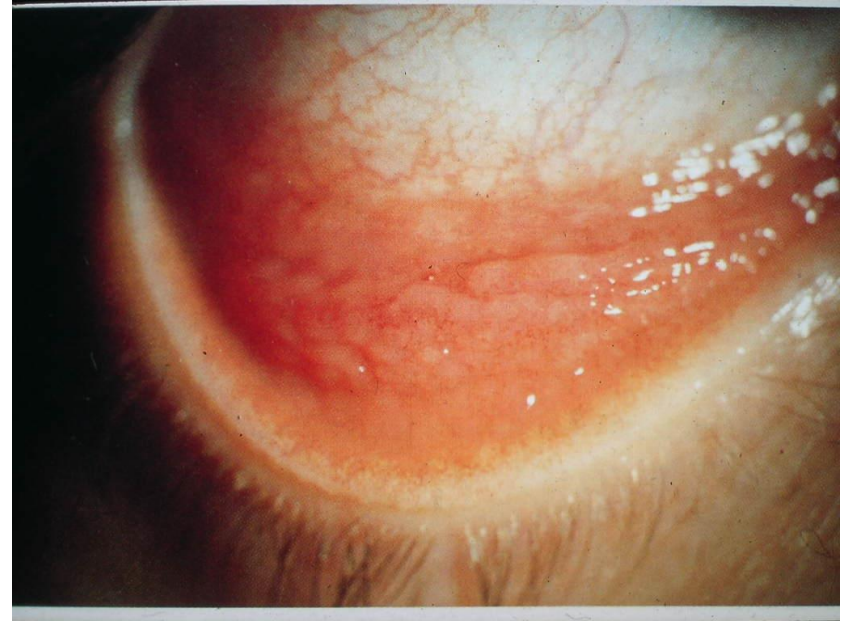

BASİT BAKTERİYEL KONJONKTİVİT

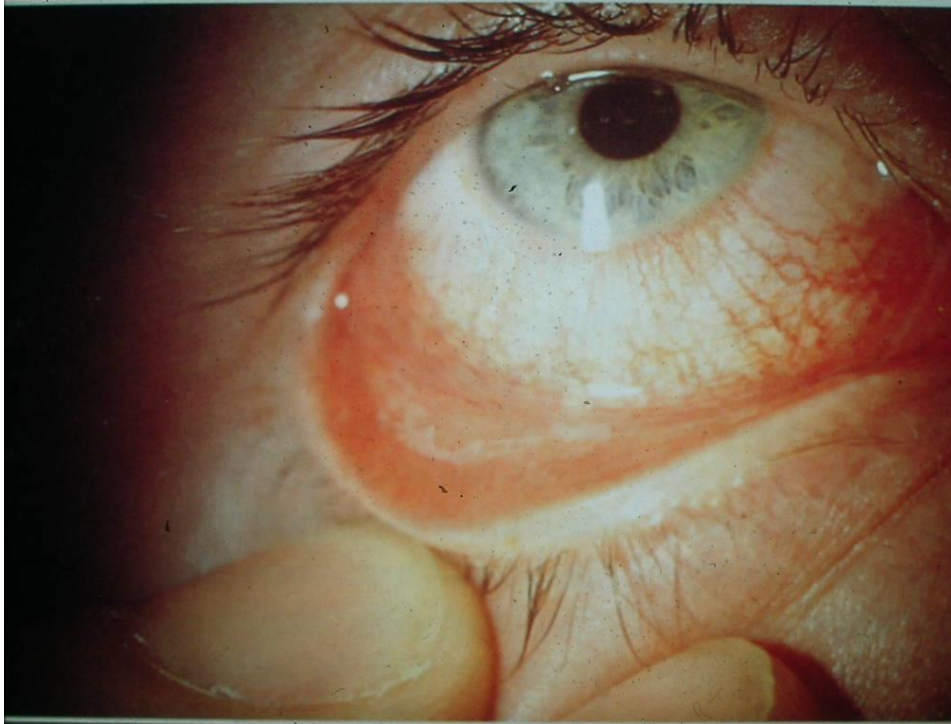

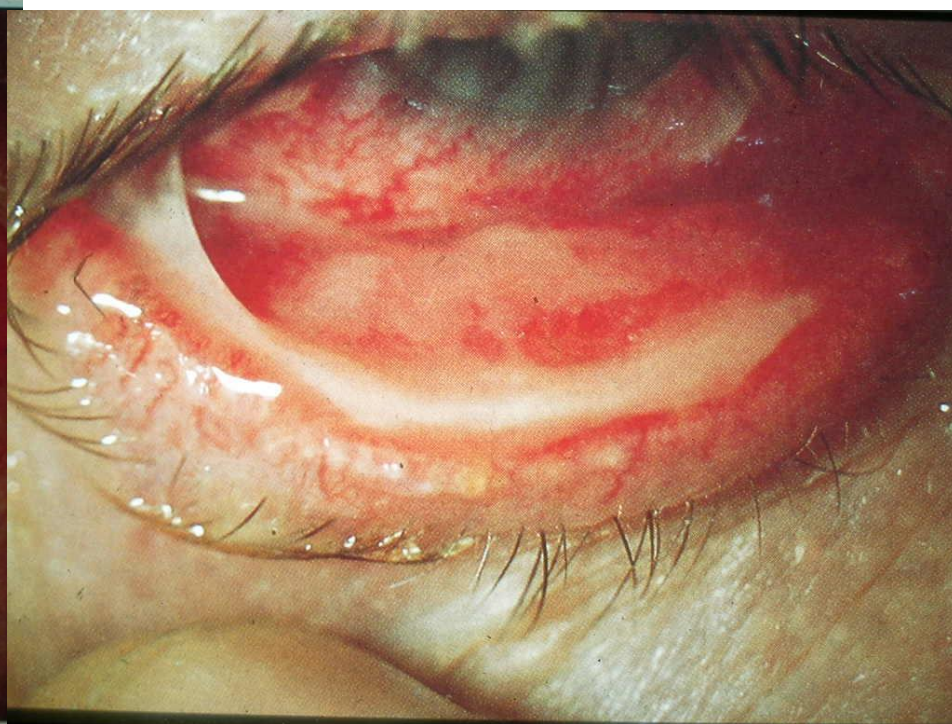

GONOKOKKAL KERATOKONJONKTIVIT



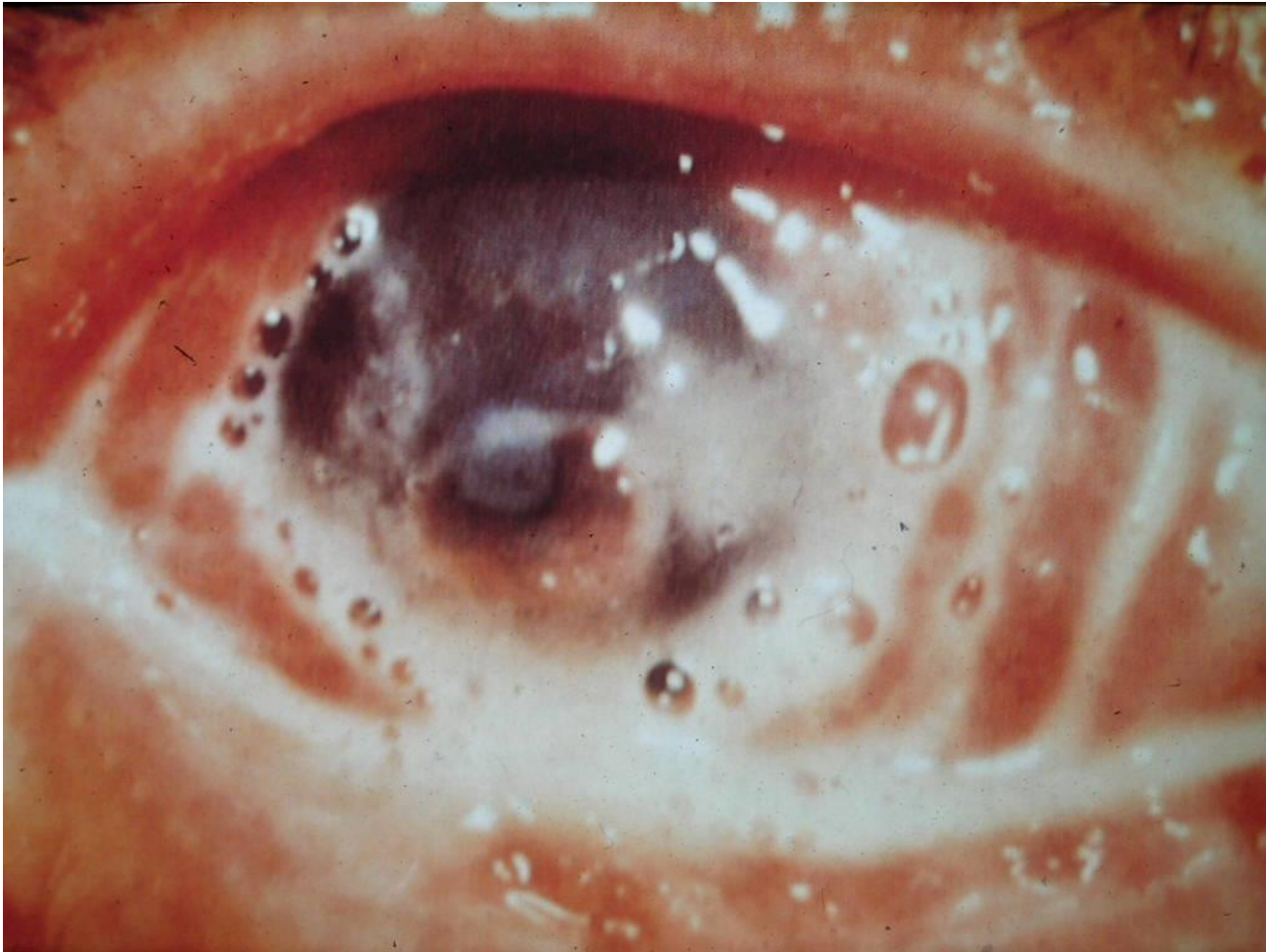

ADENOVİRAL

KERATOKONJONKTİVİT



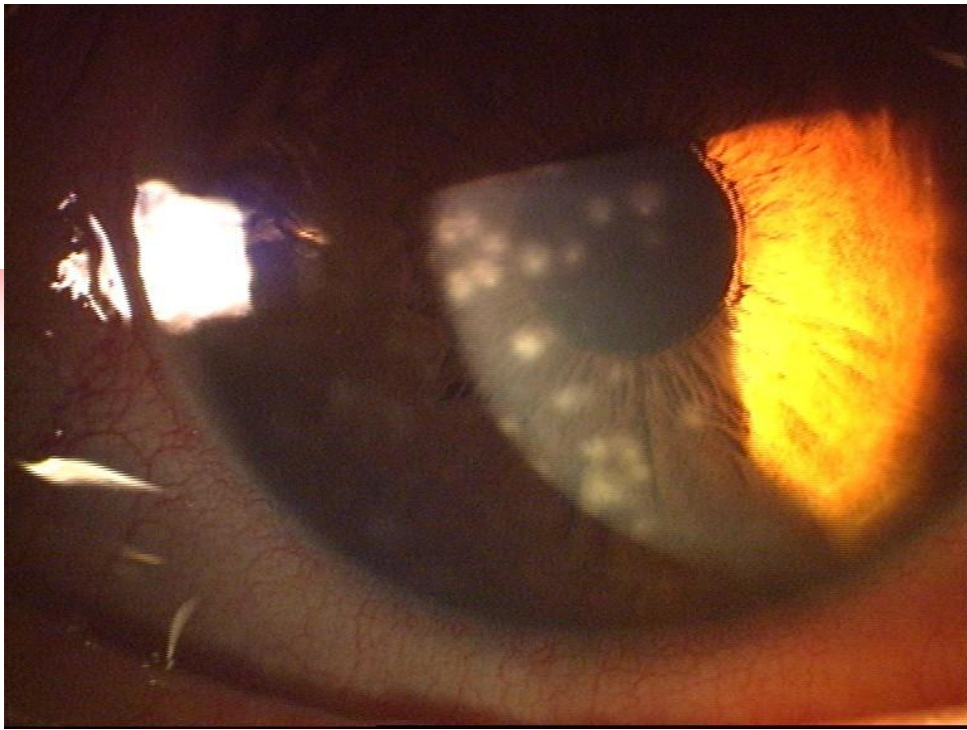

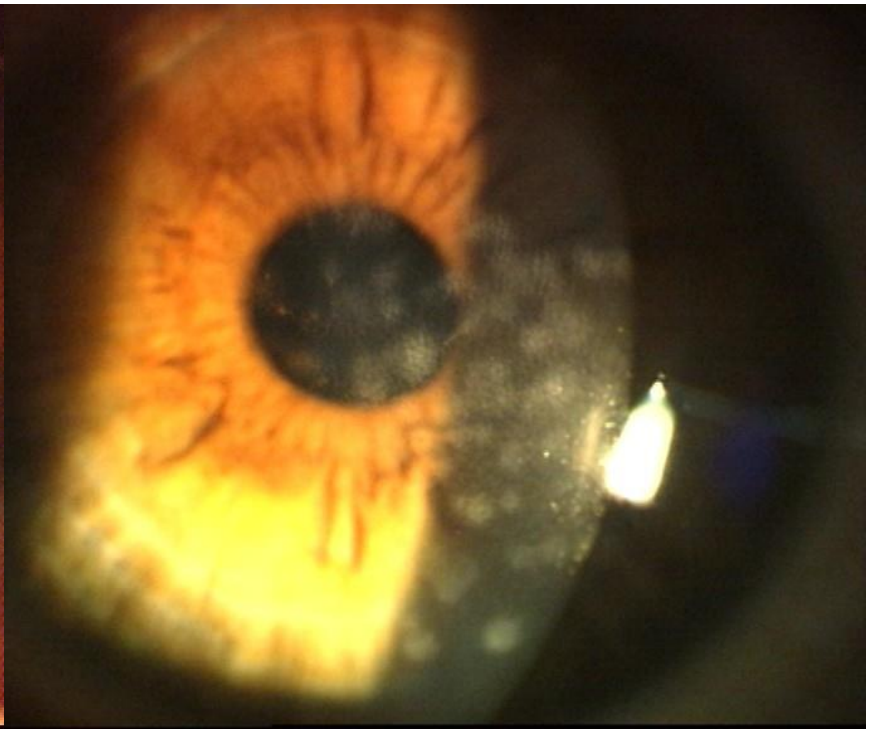

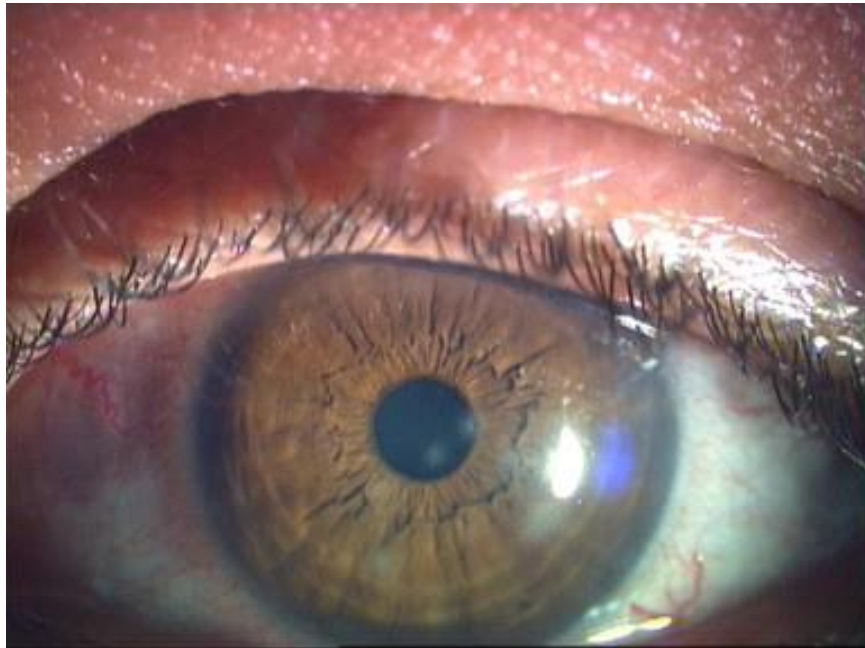

KLAMİDYAL KONJONKTİVİT



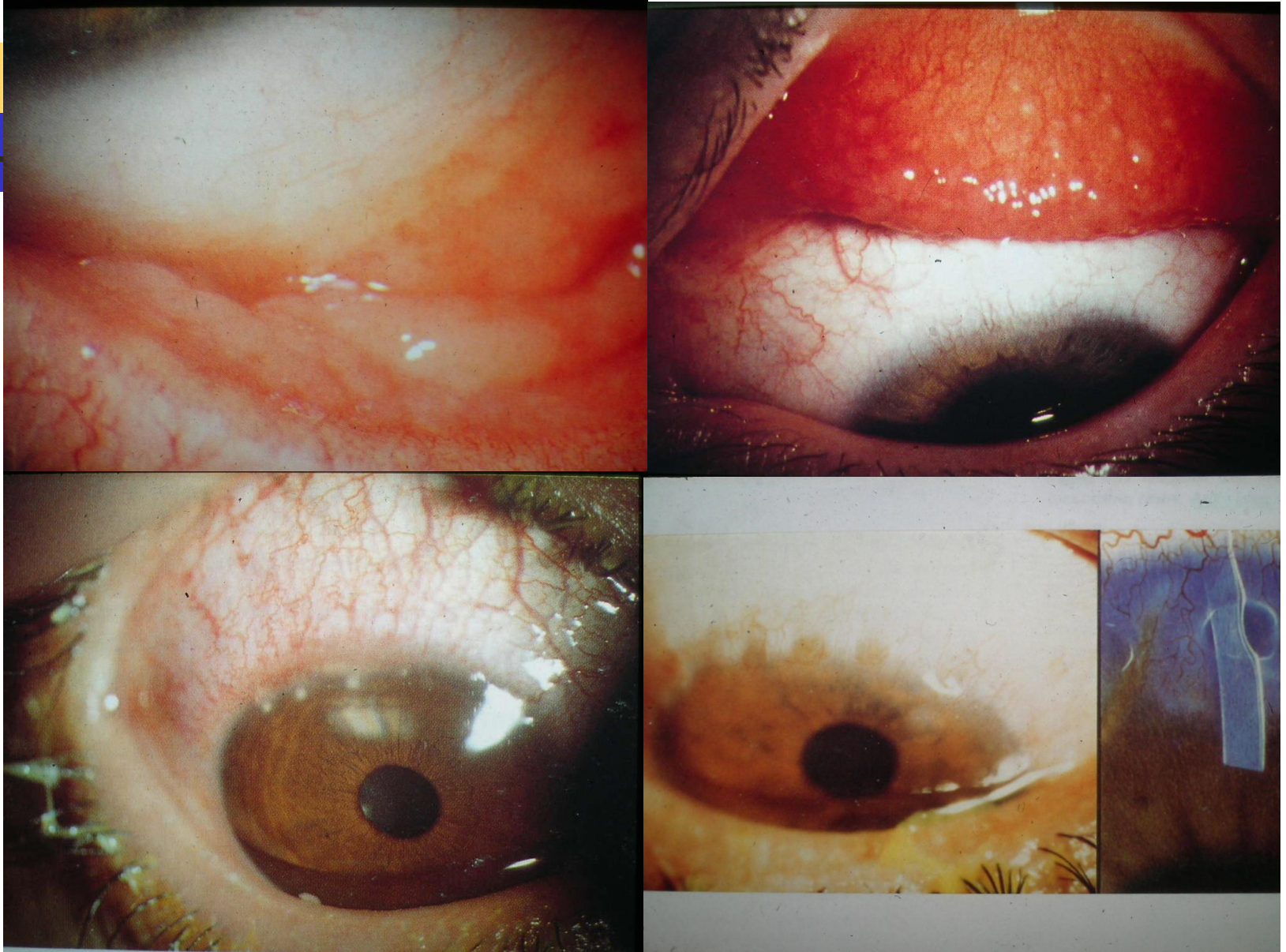

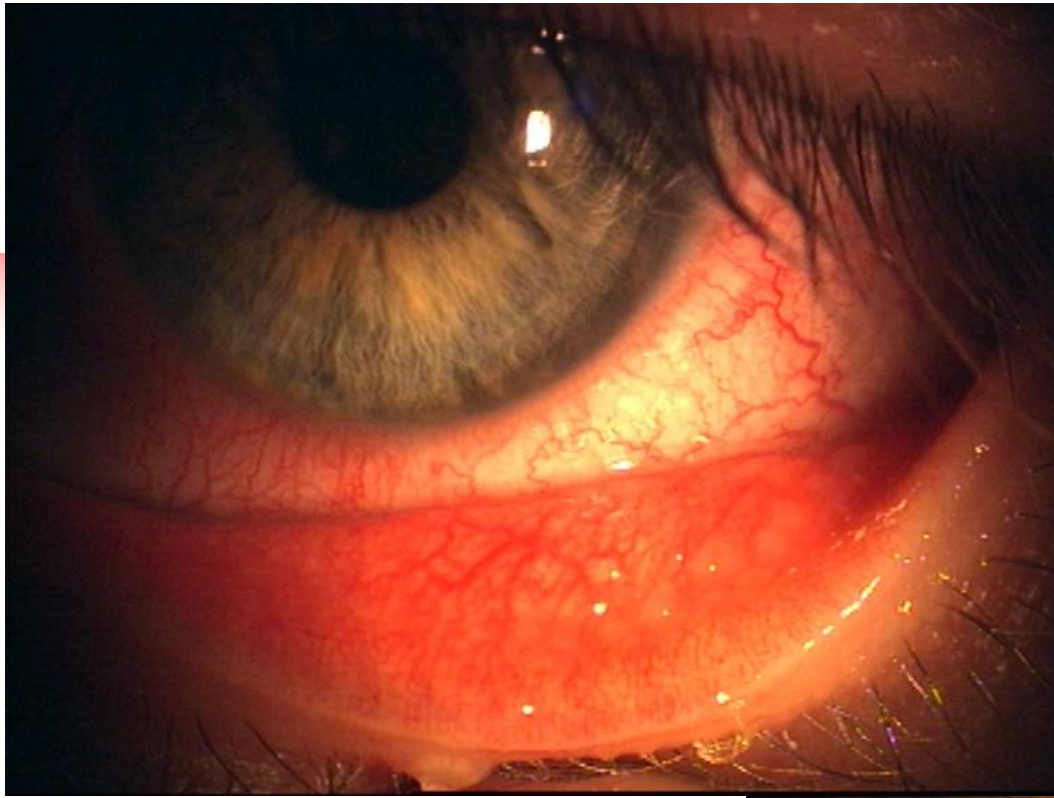

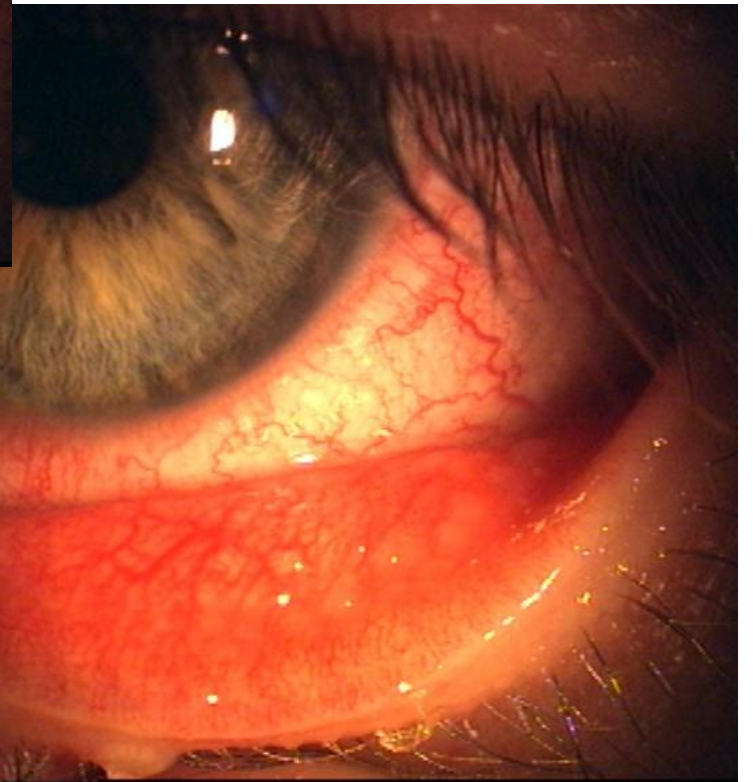

TRAHOM





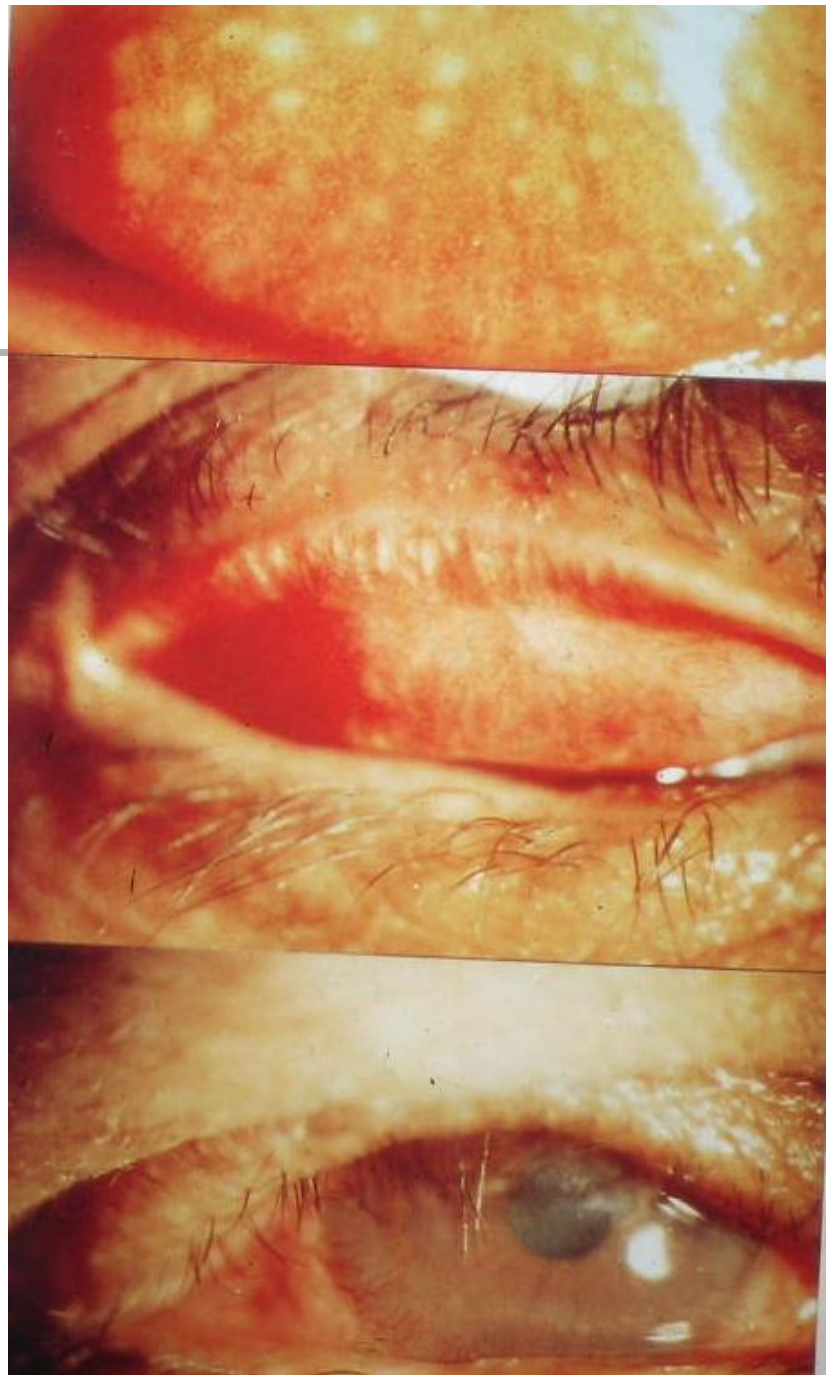

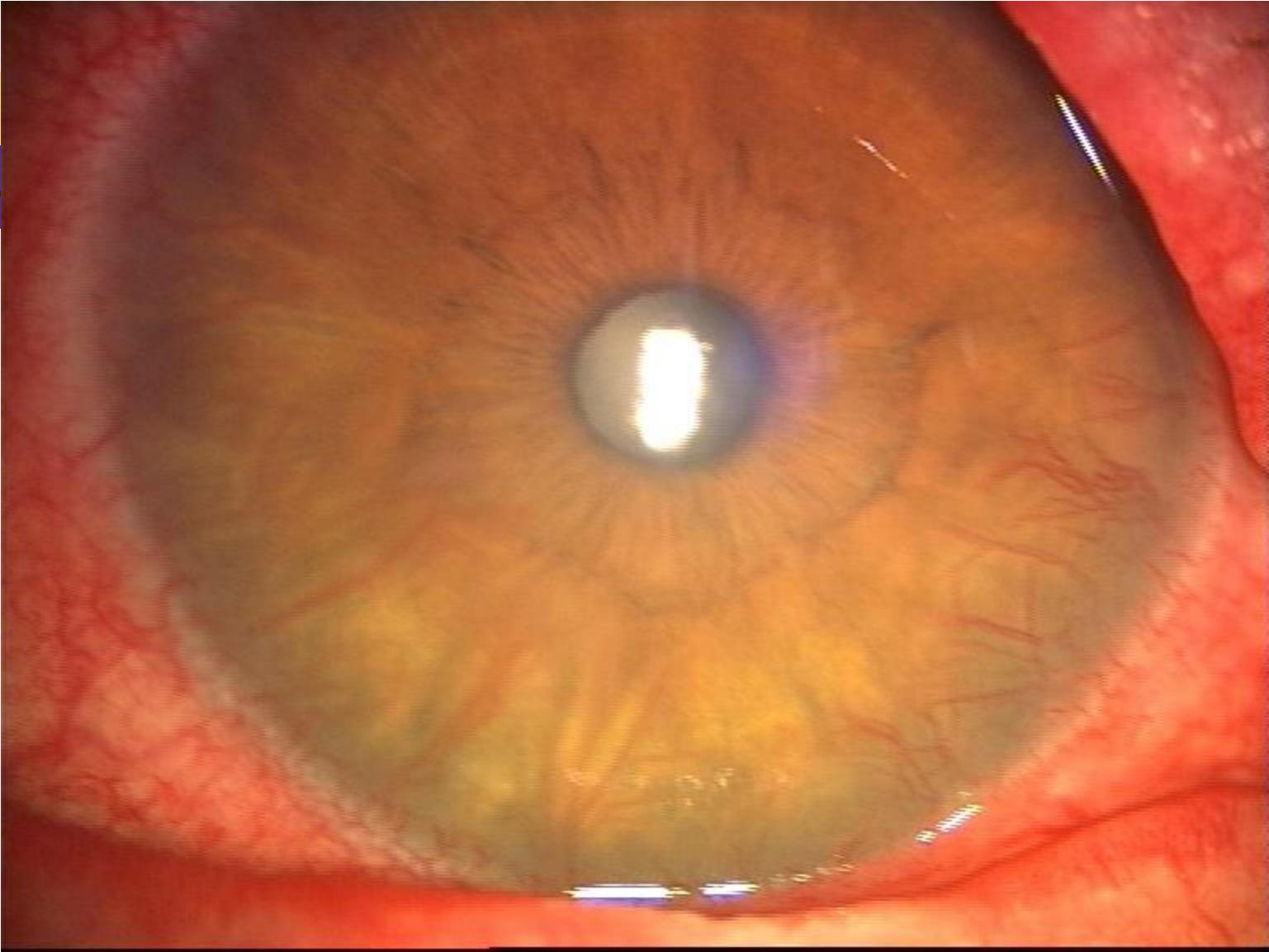

Pannus

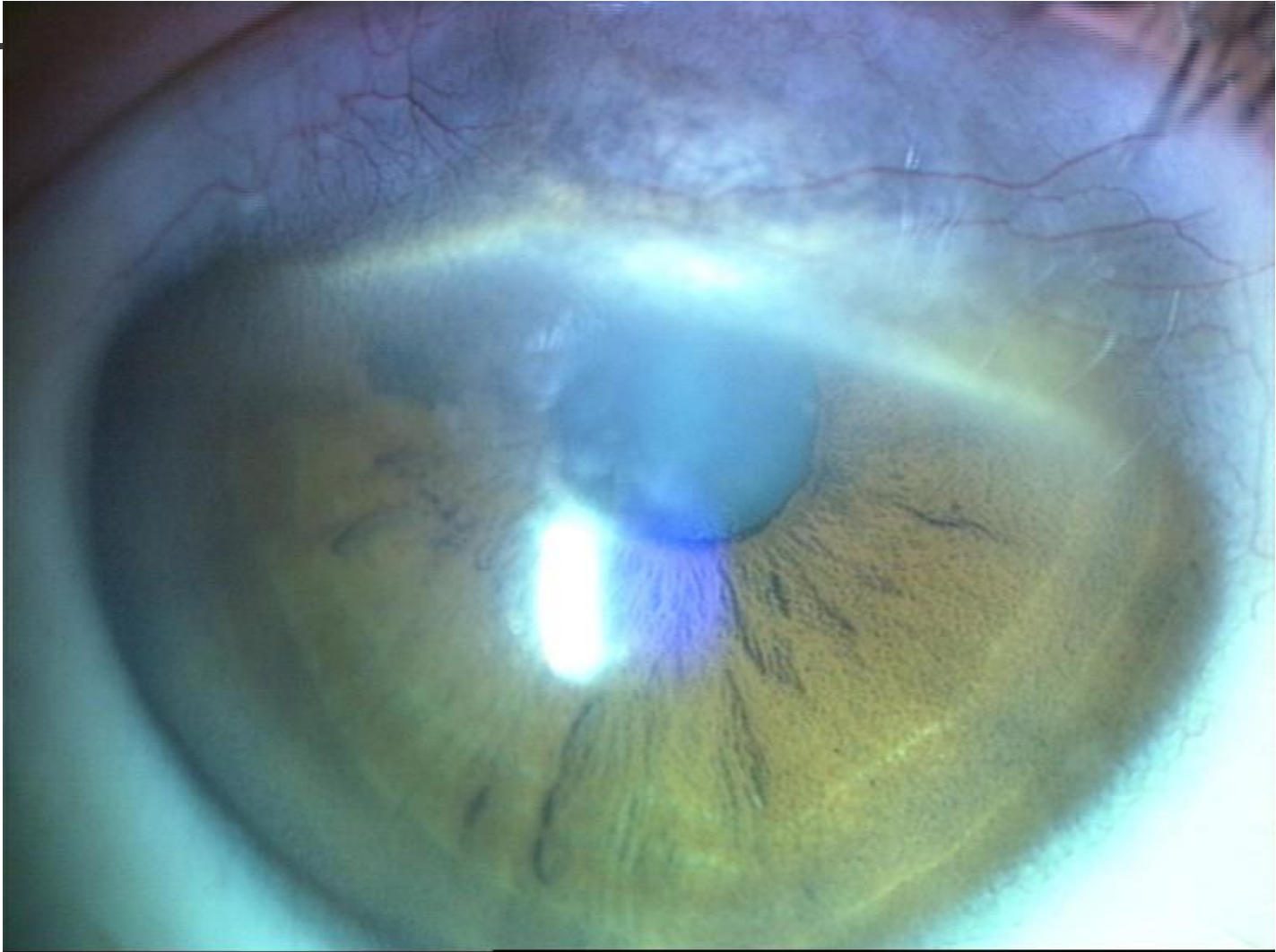

NEONATAL KONJONKTİVİT



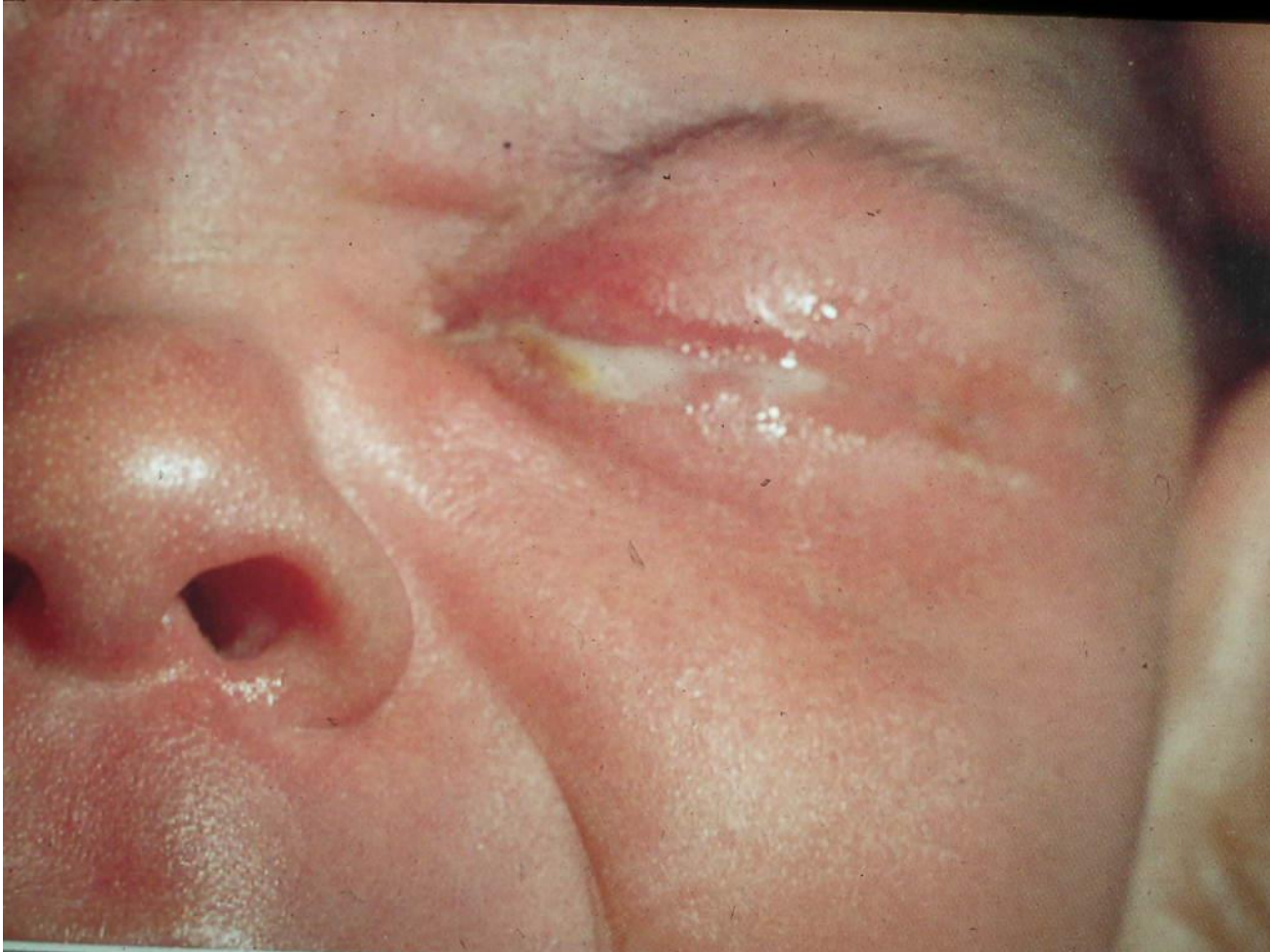

ALLERJİK KONJONKTİVİT

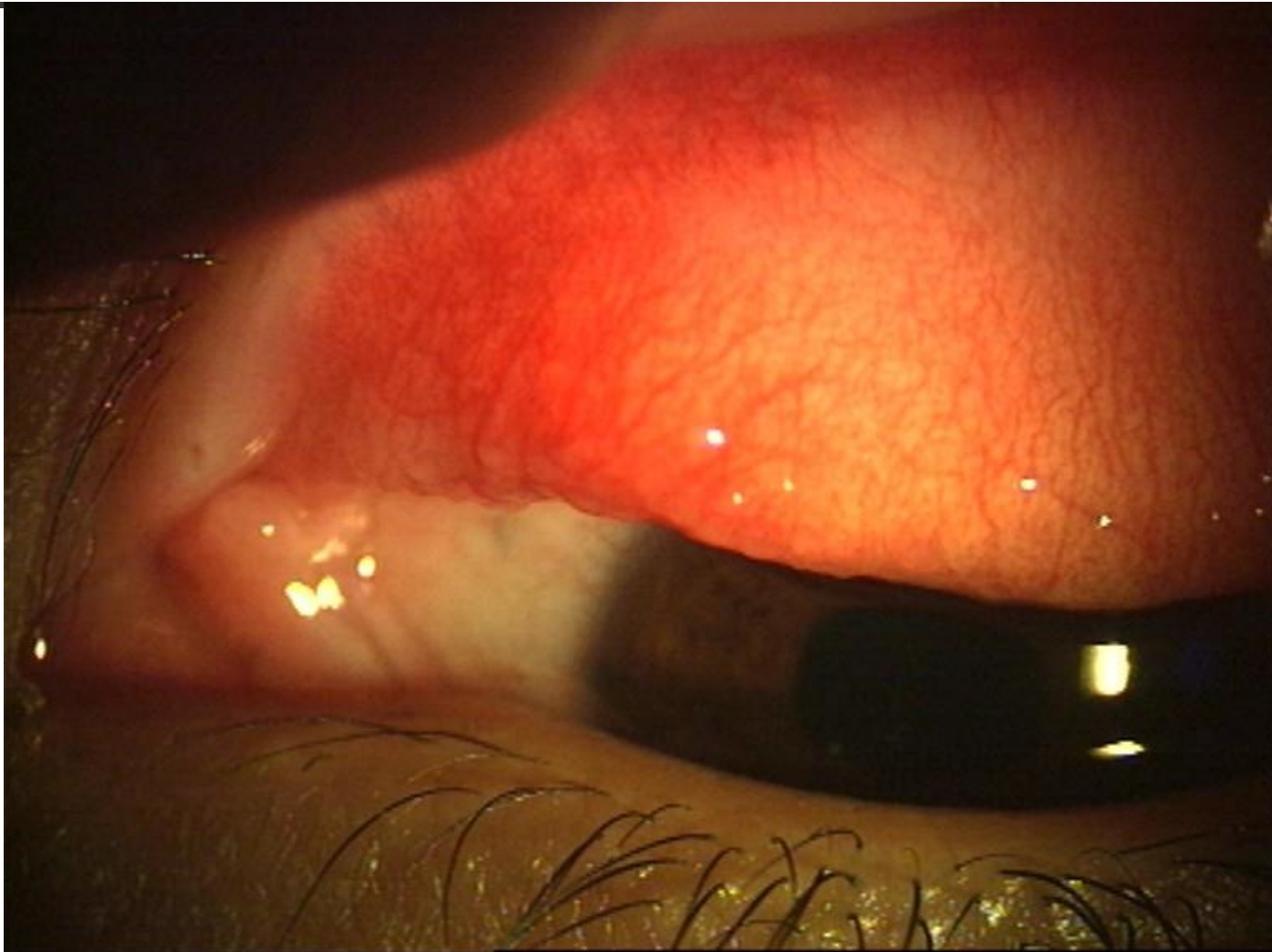

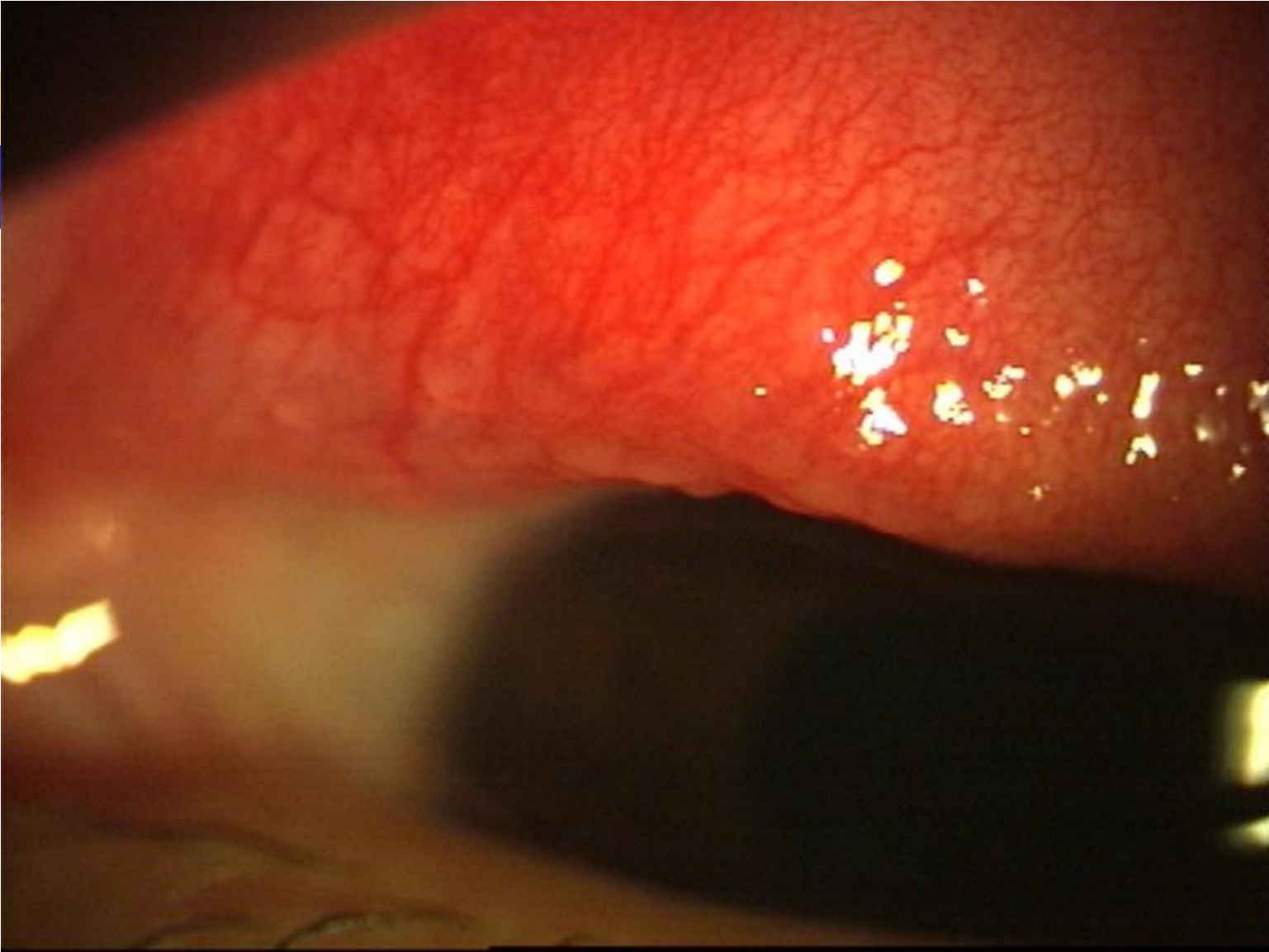

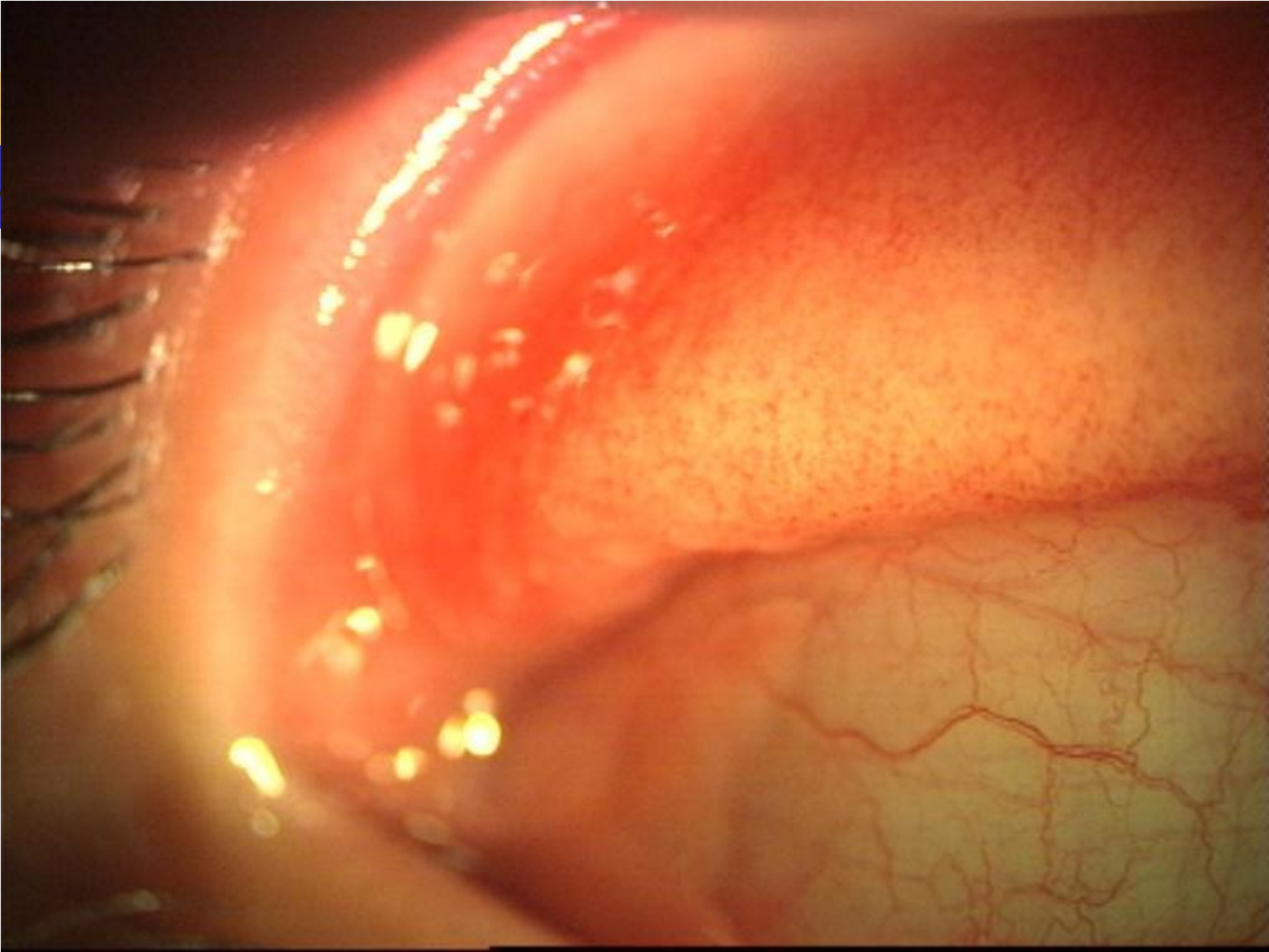

VERNAL KONJONKTİVİT

- Kapak tipi
- Limbal tip

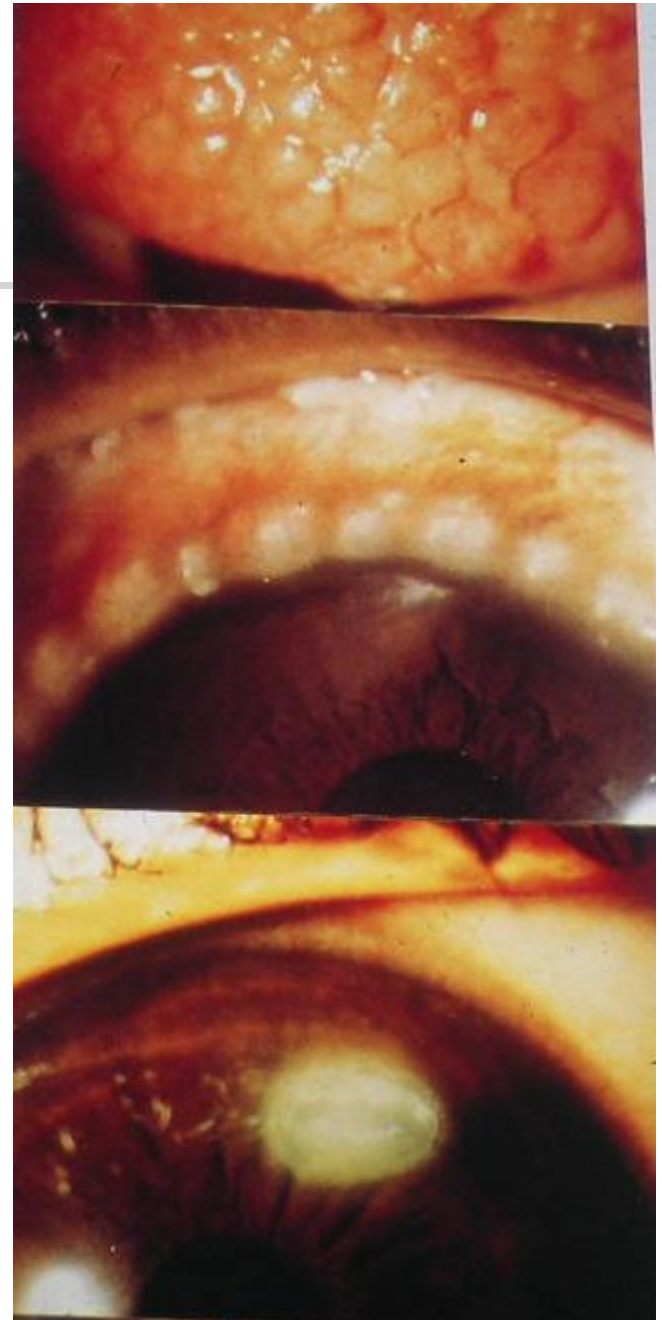

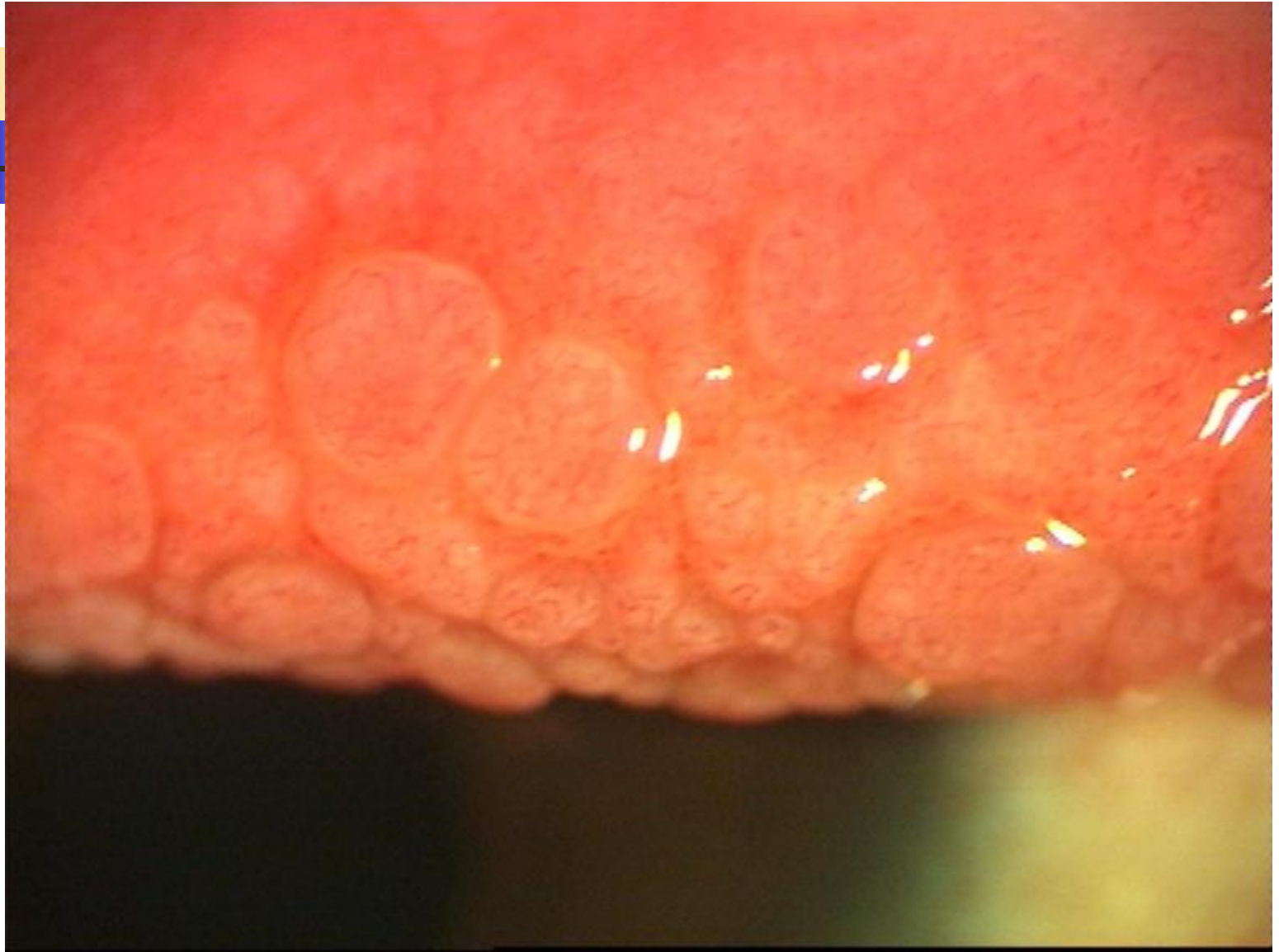

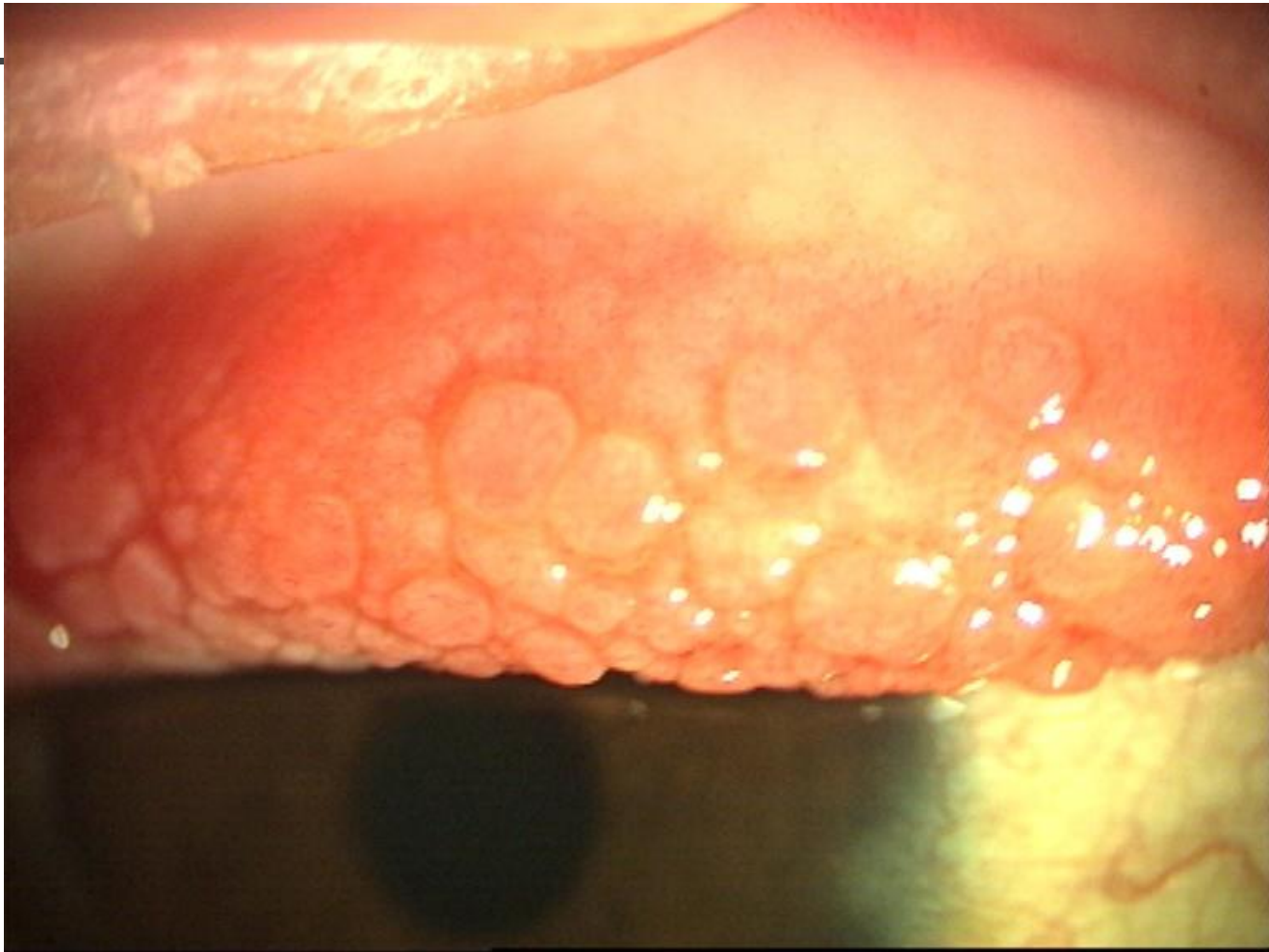

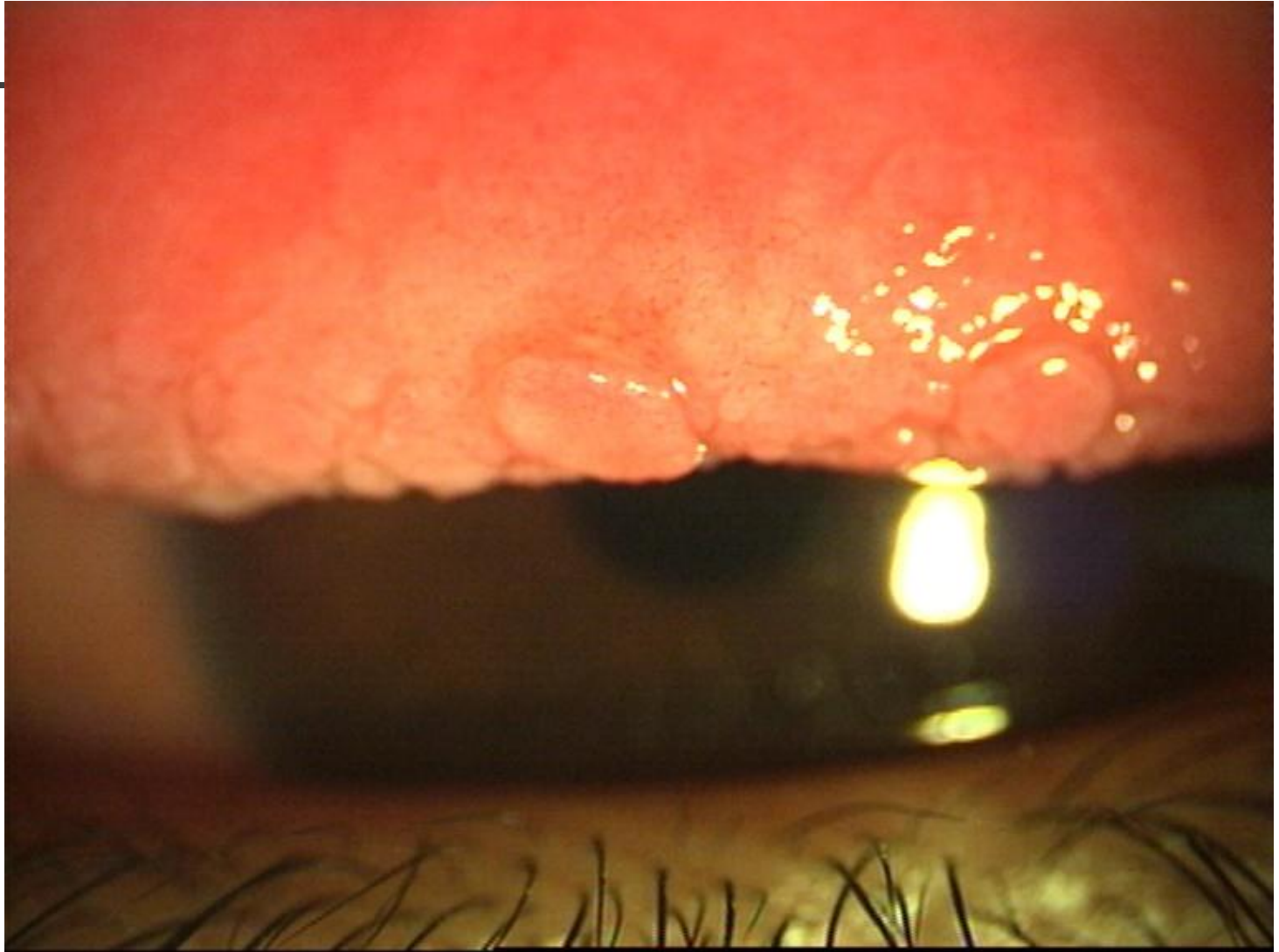

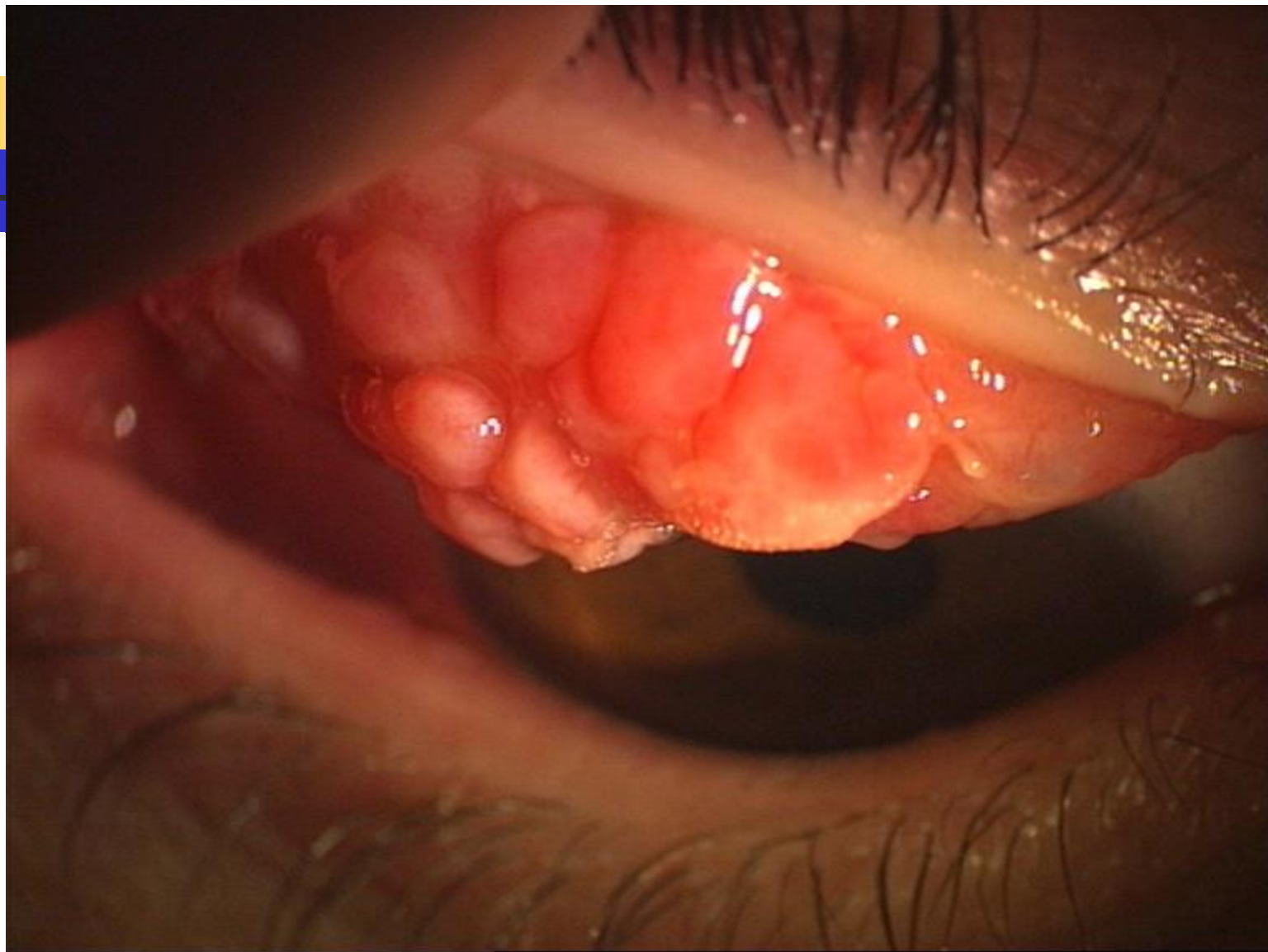

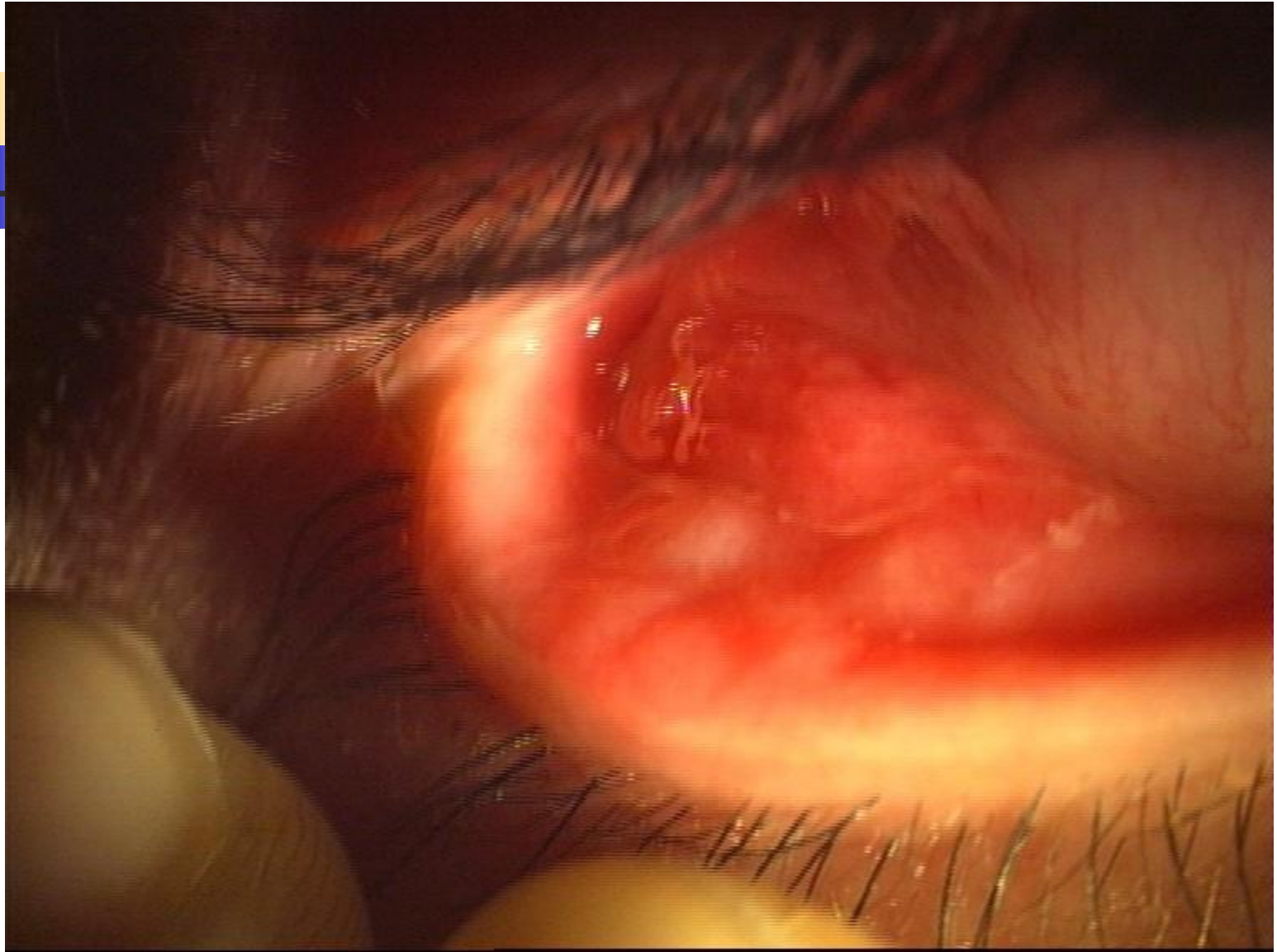

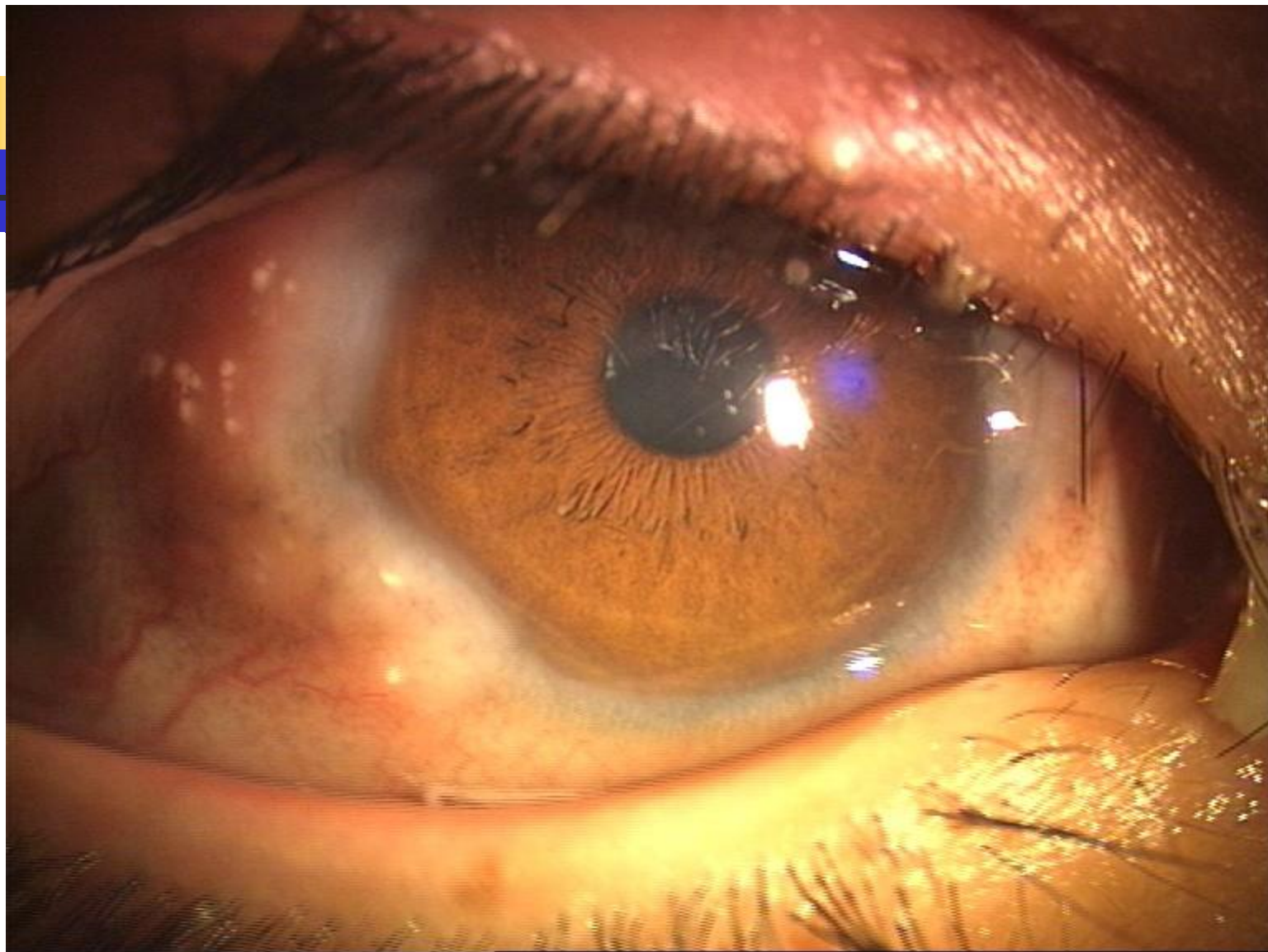

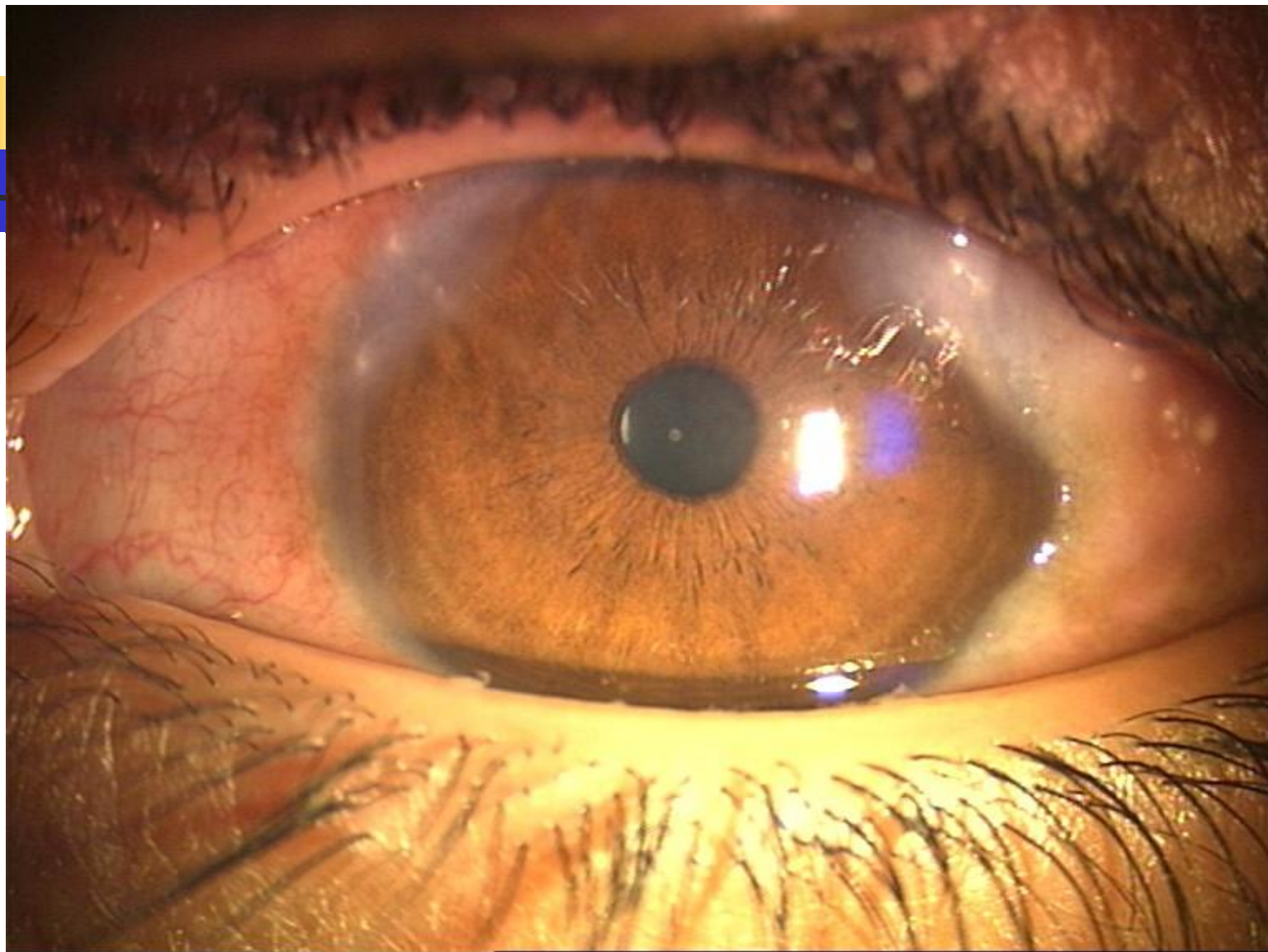

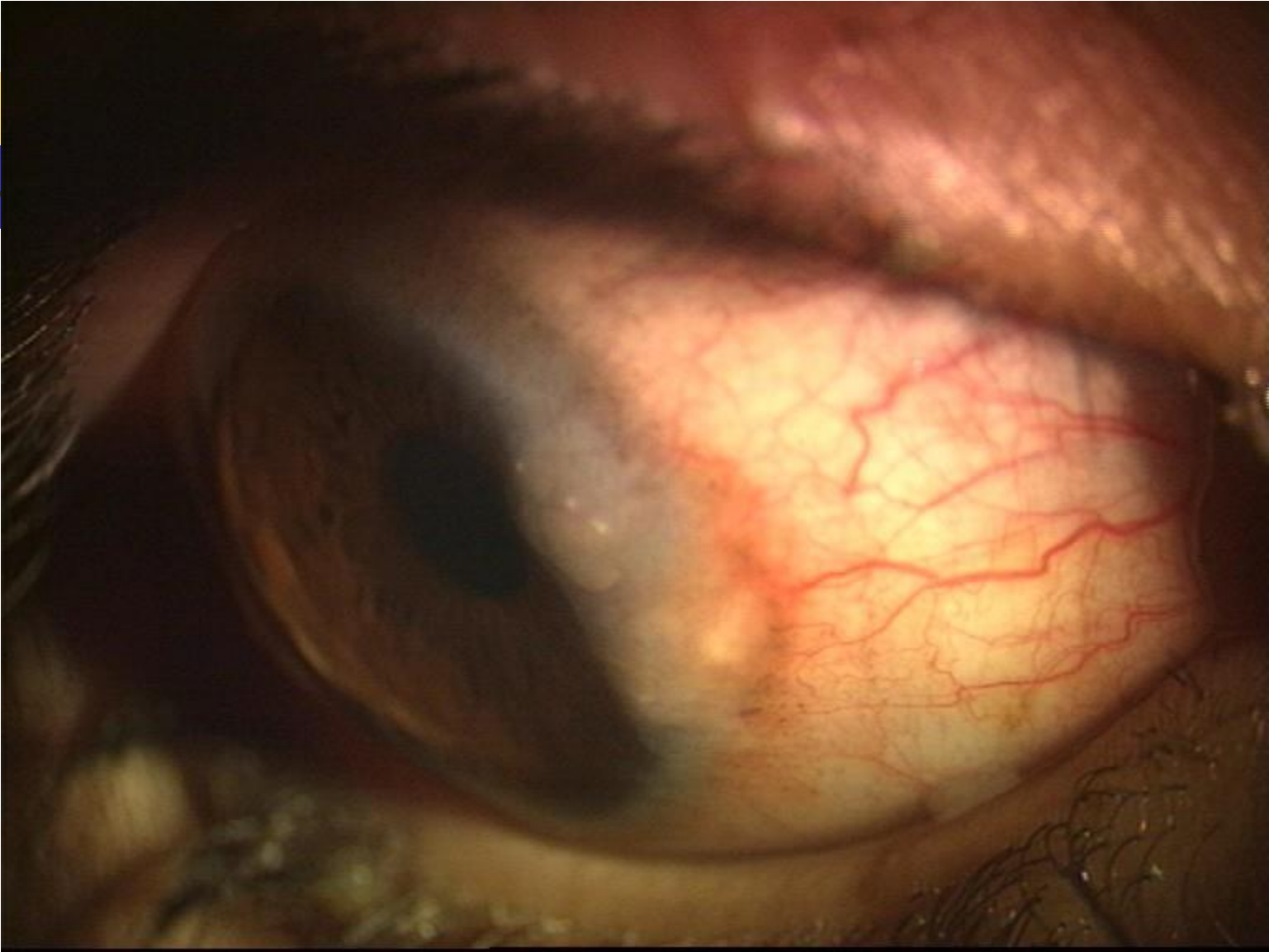

PTERJUM

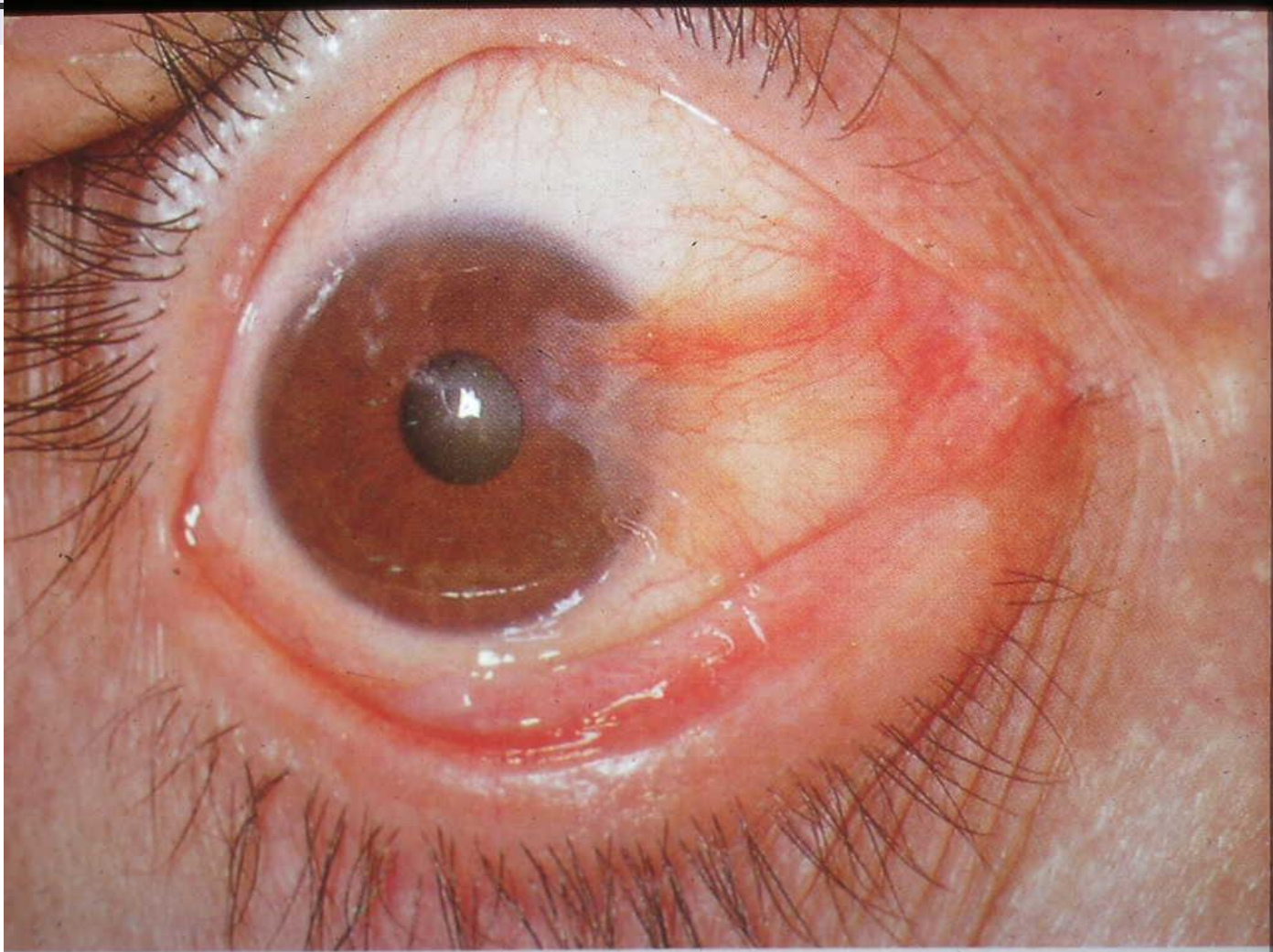

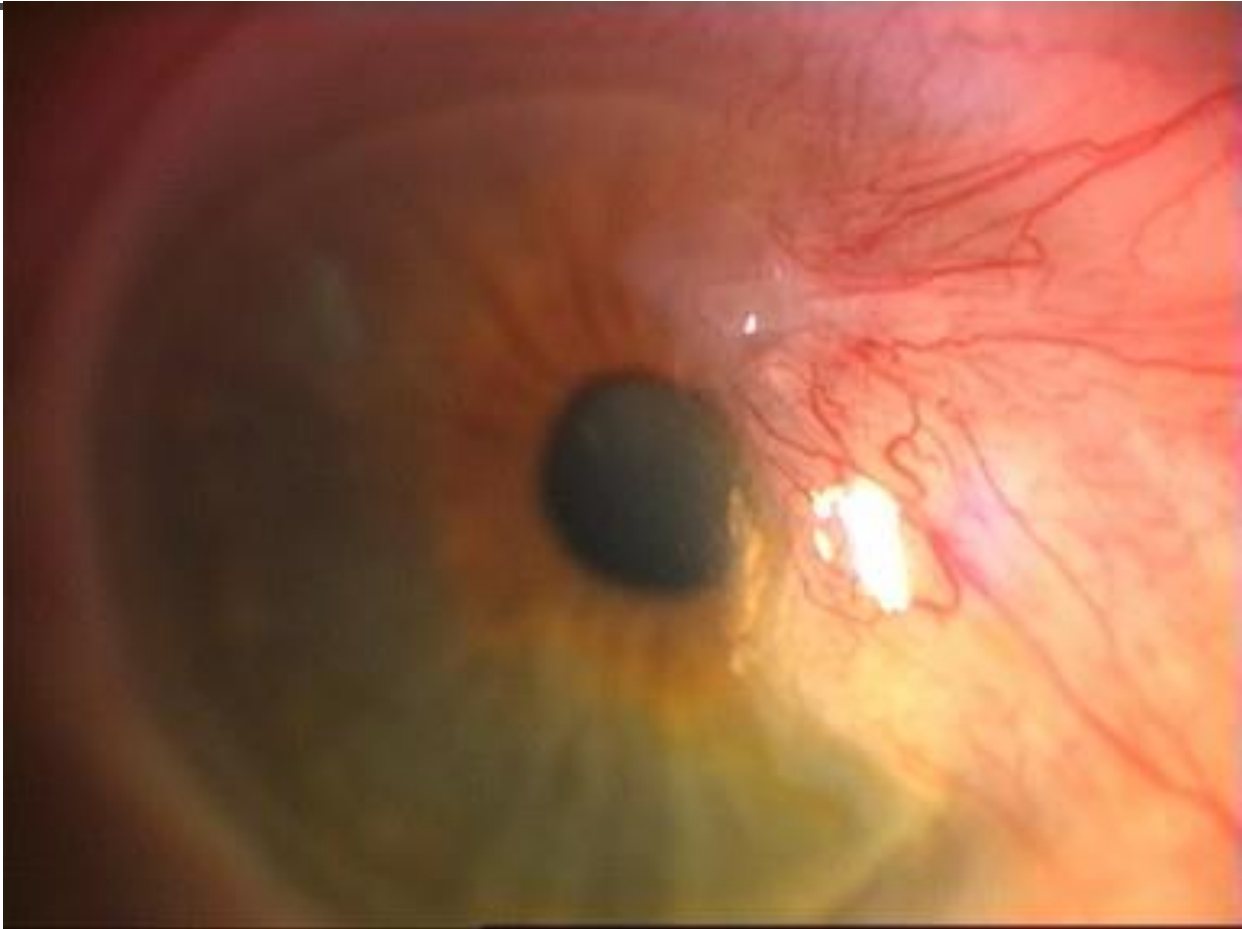

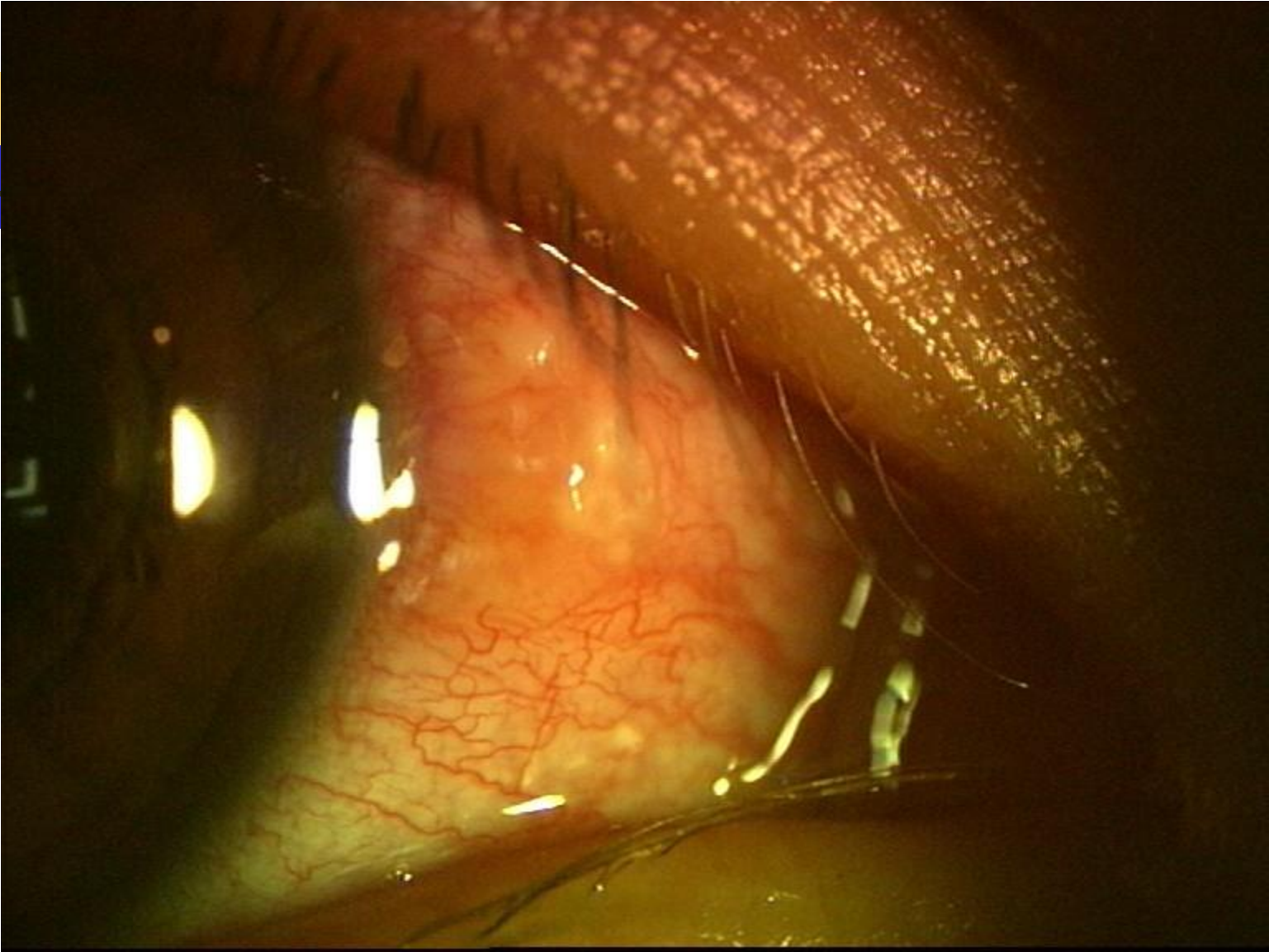

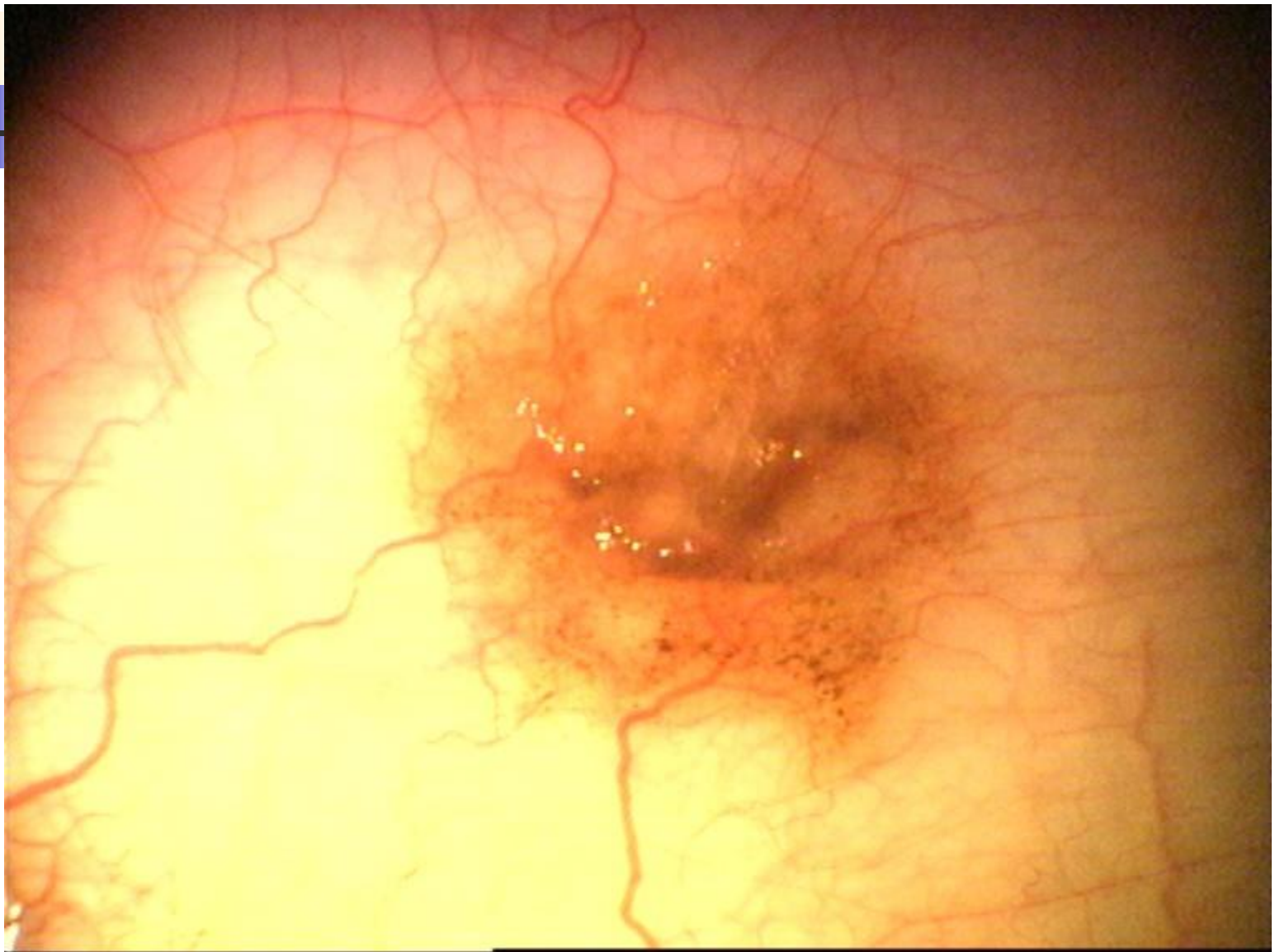

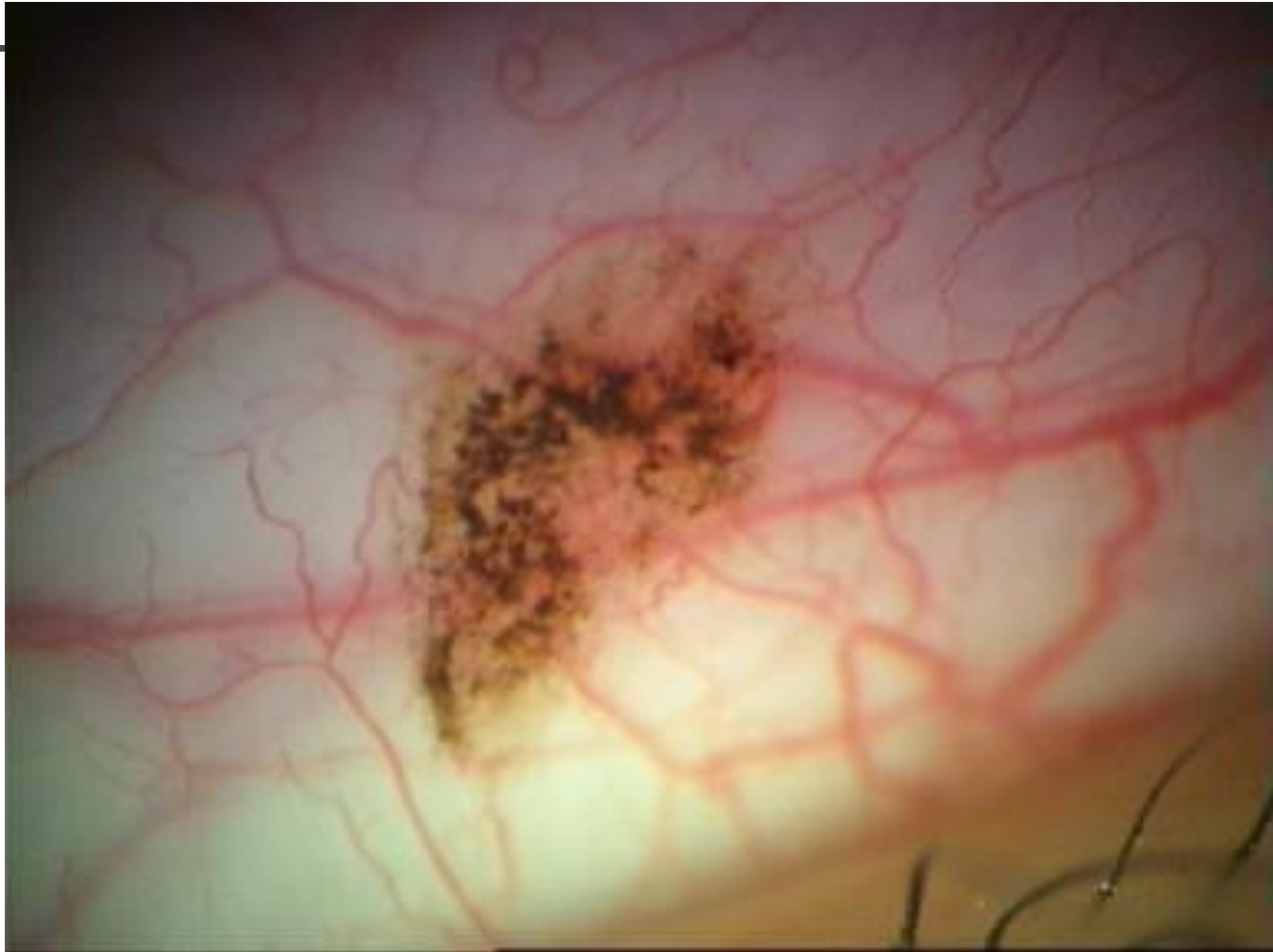

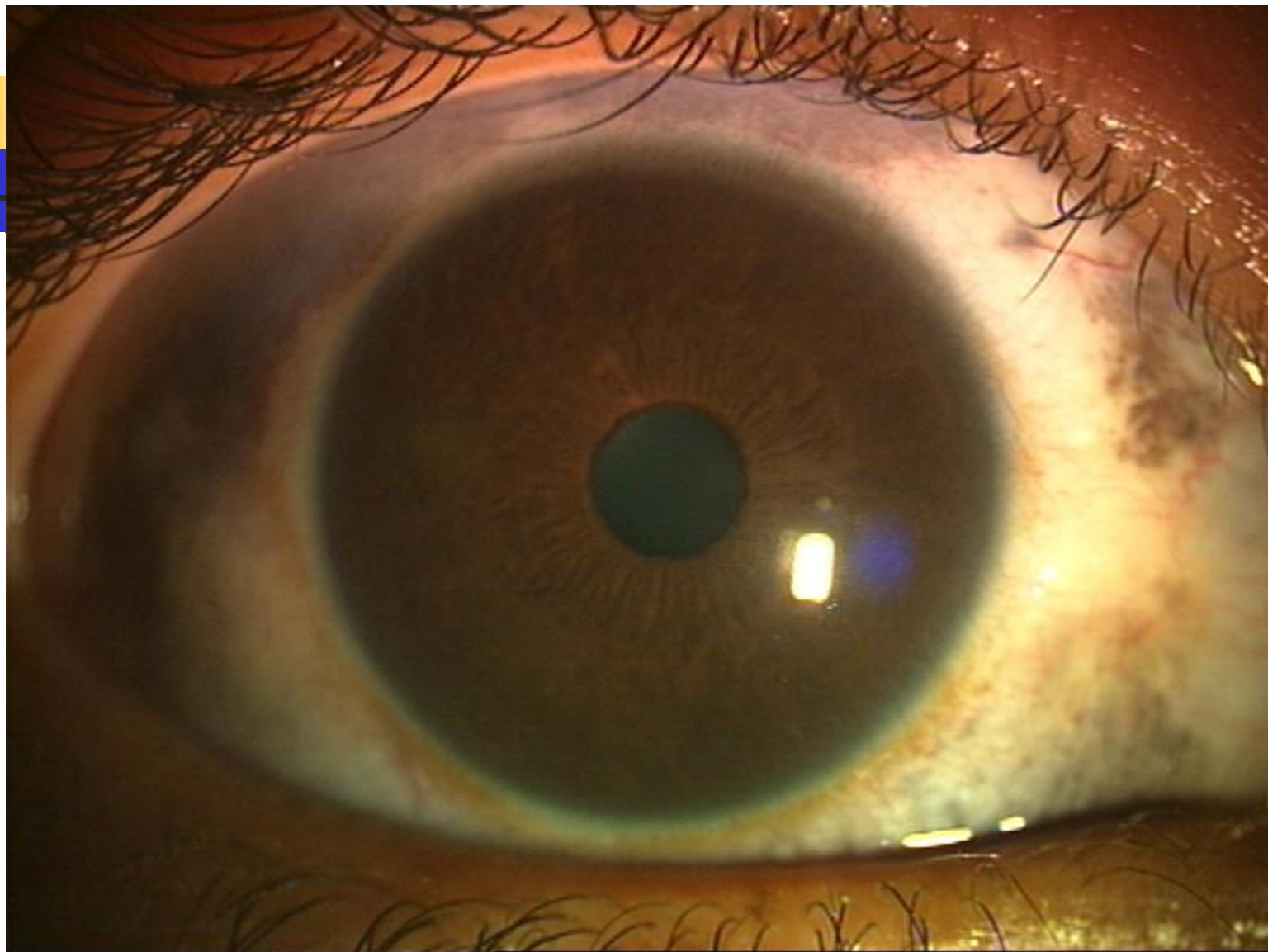

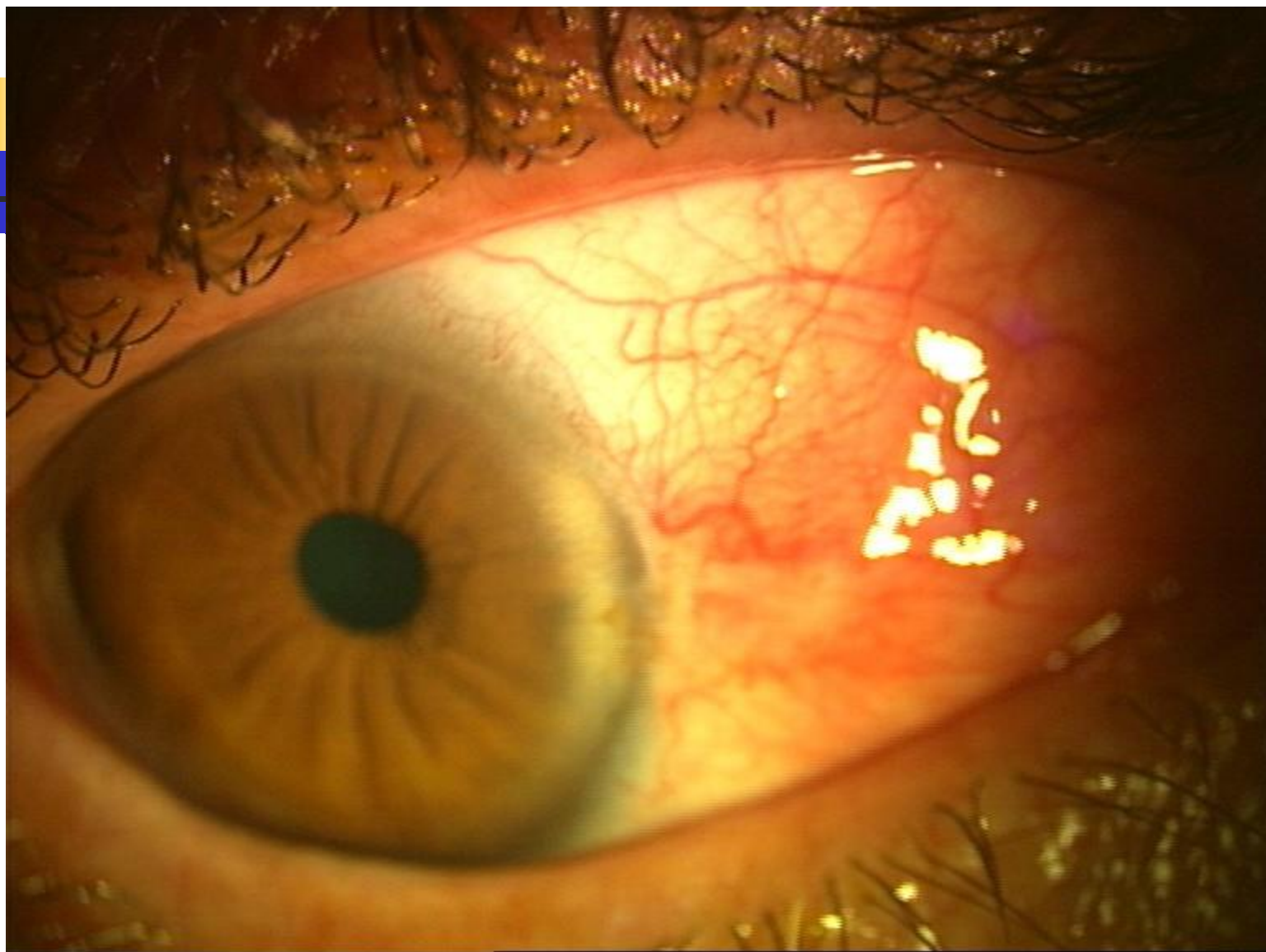

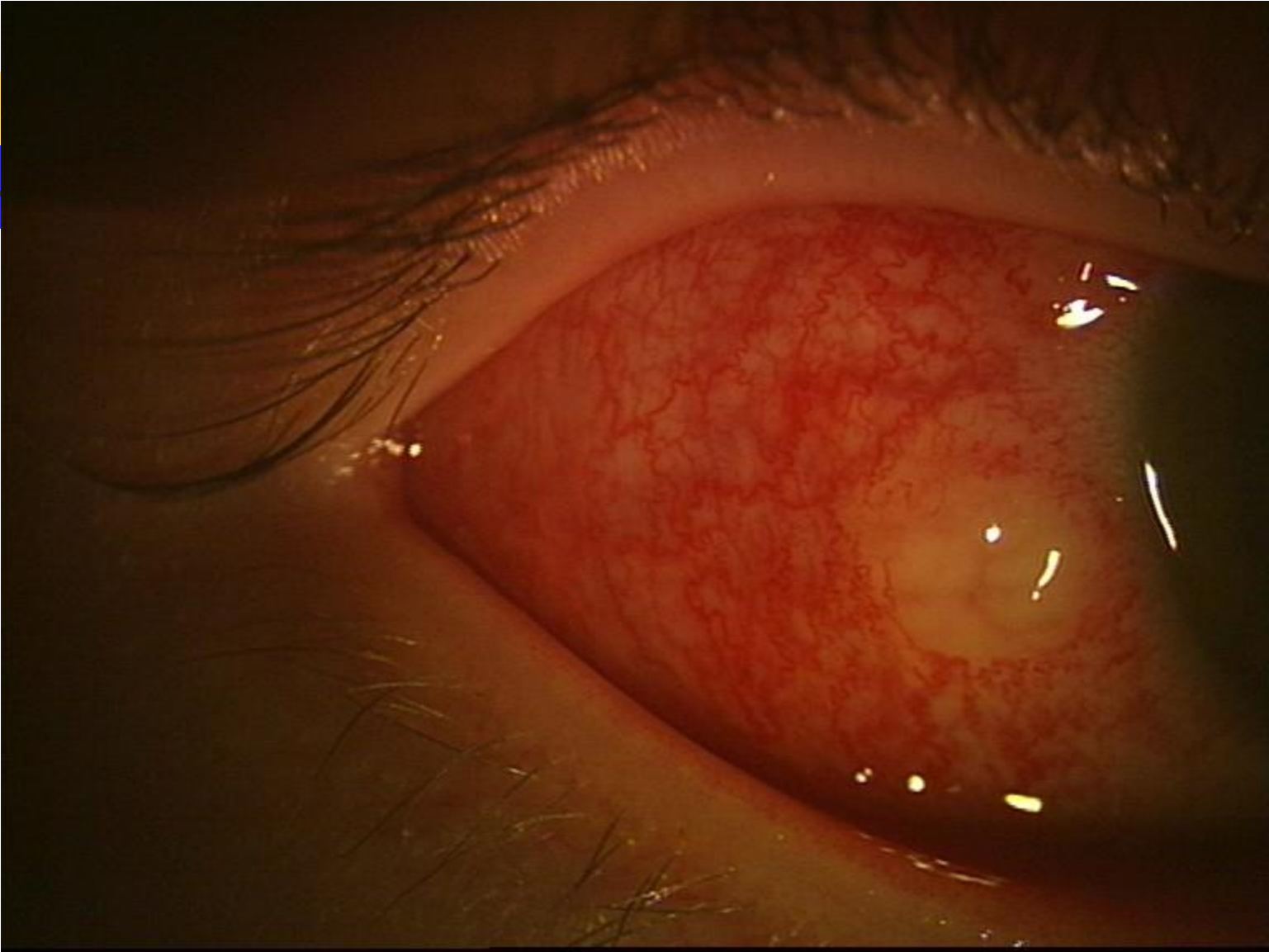

Anterior stafilom (Skleromalasia perforans)

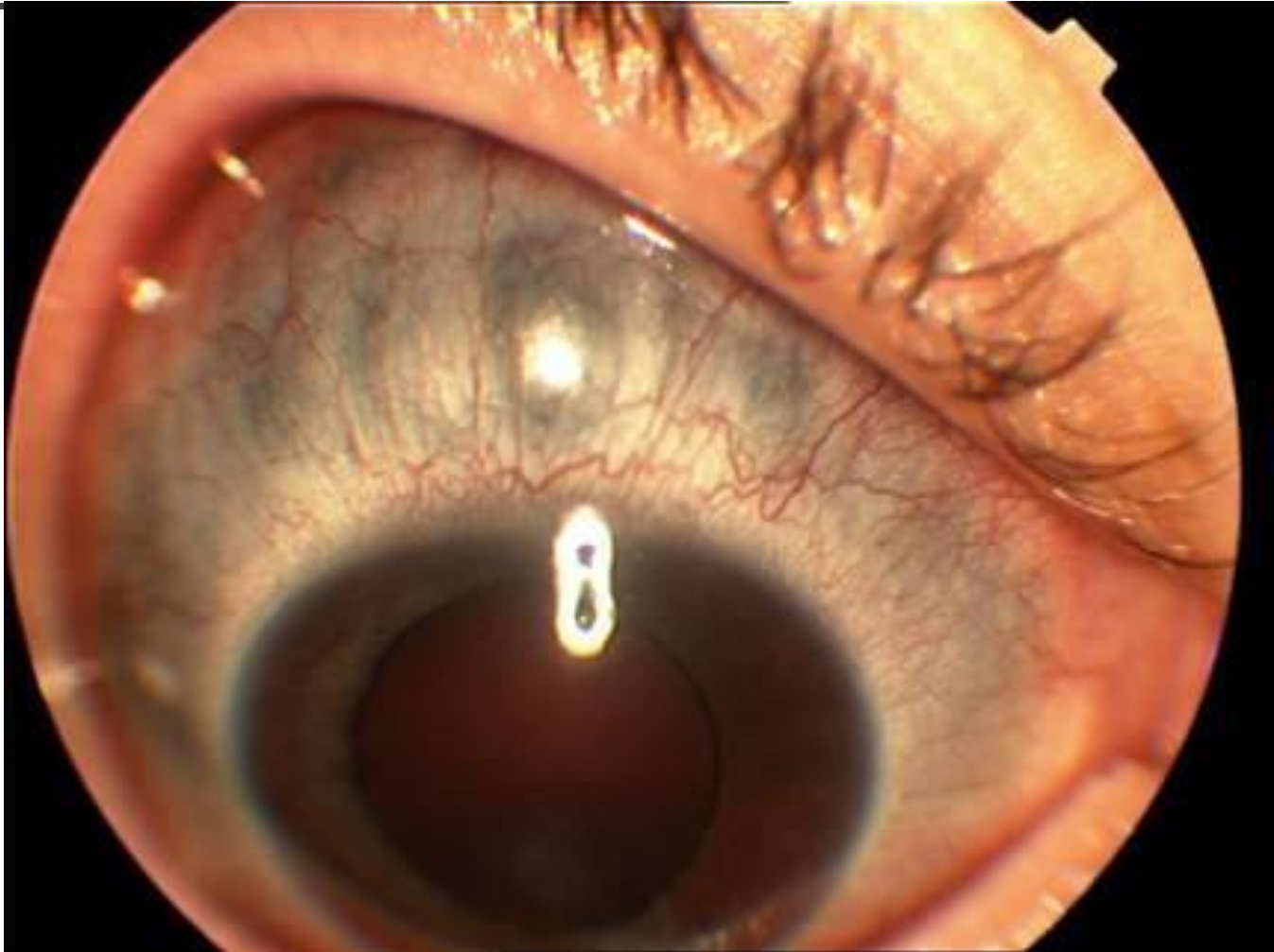

Posterior Blefarit

Marjinal keratit

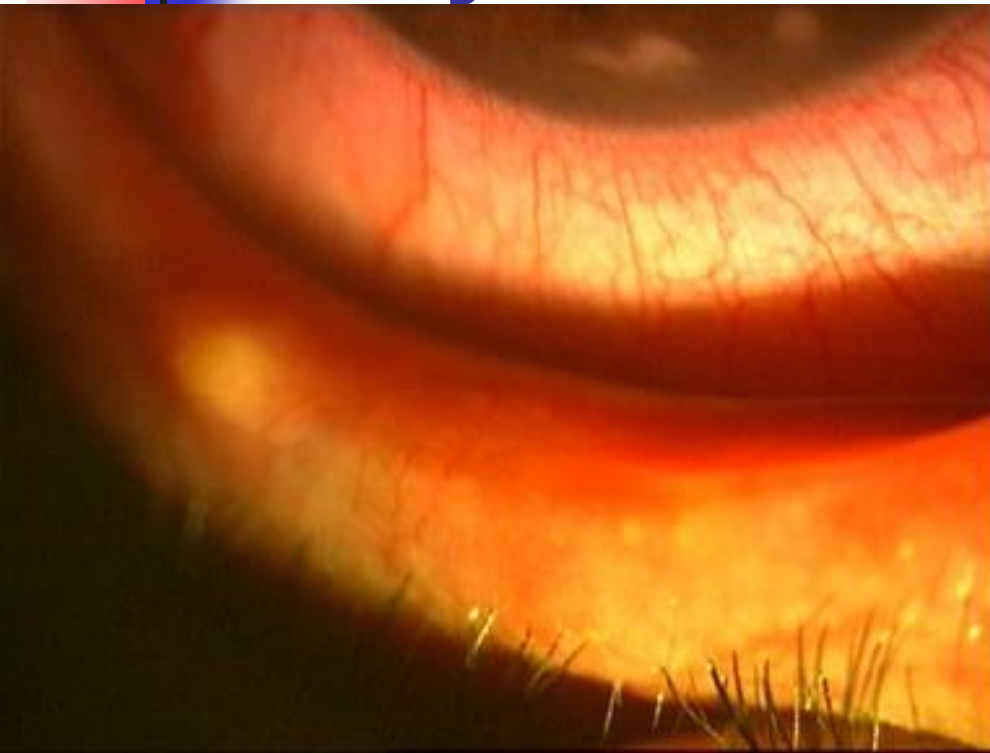

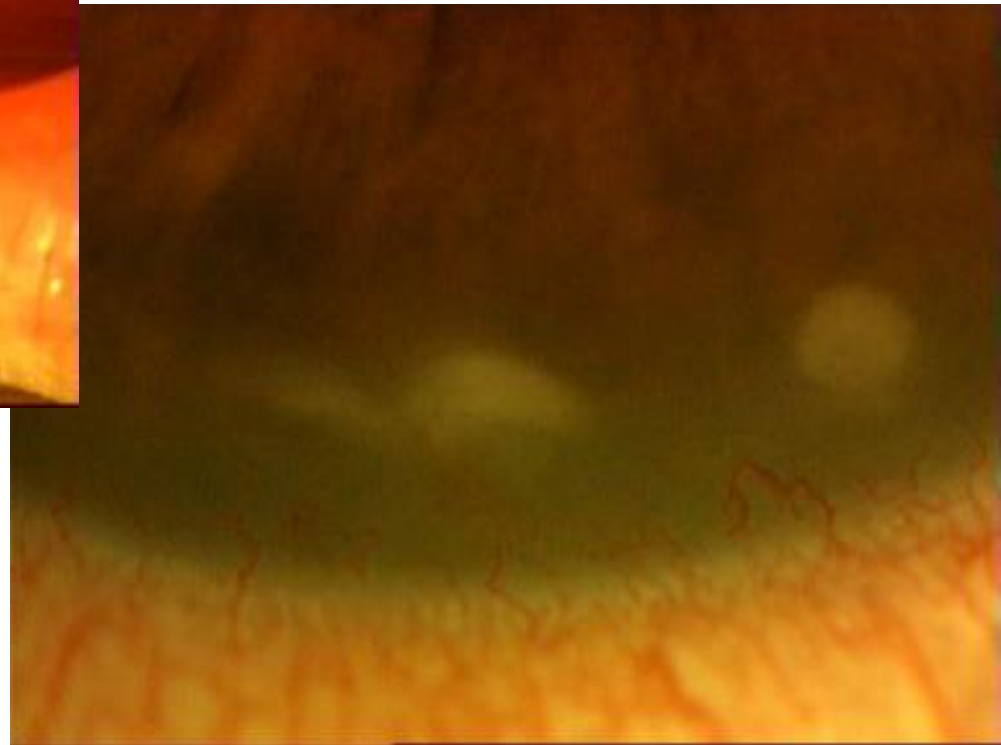

Alkali Yanık



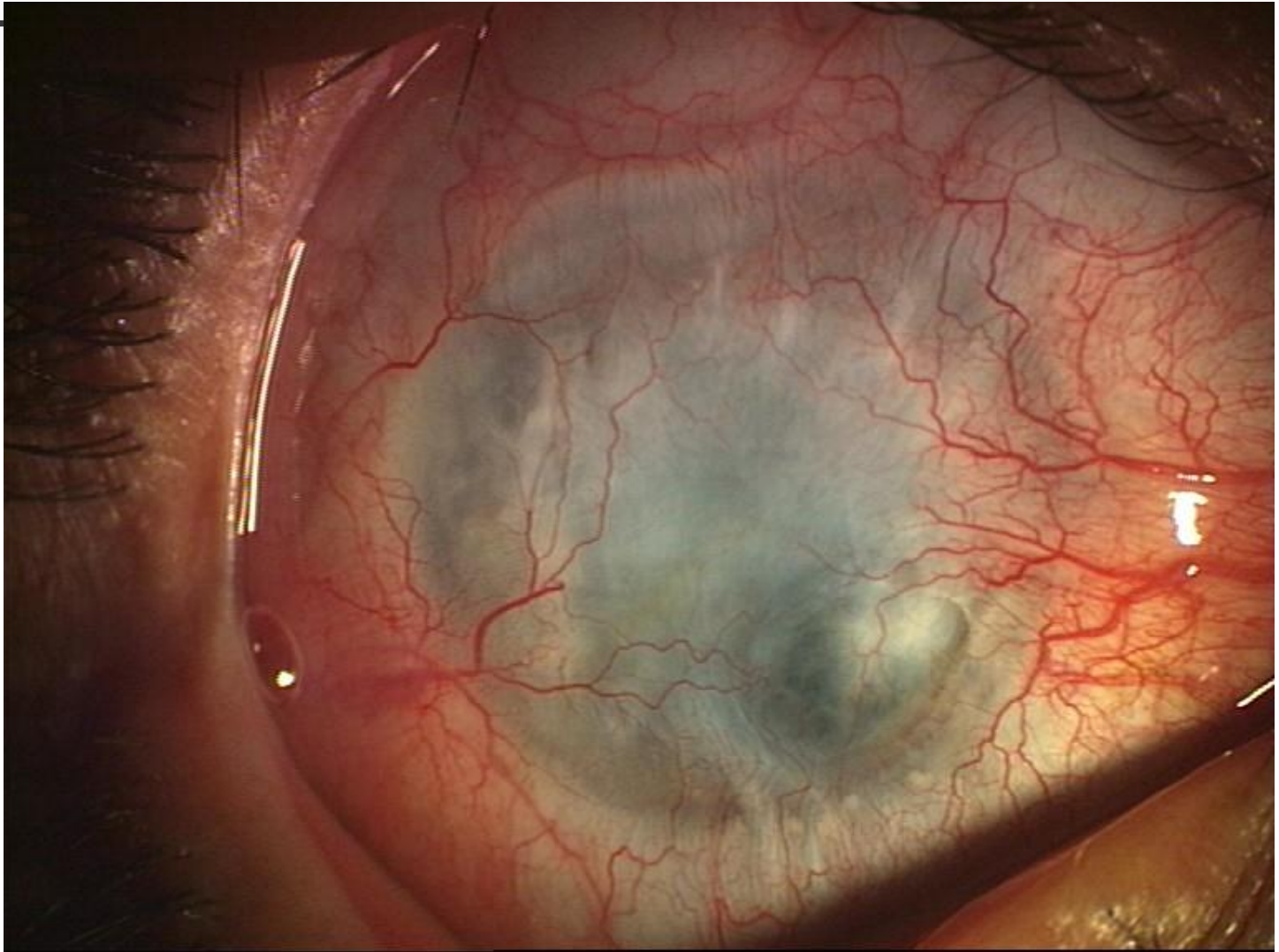

Otoimmün Konjunktivit (SJS)







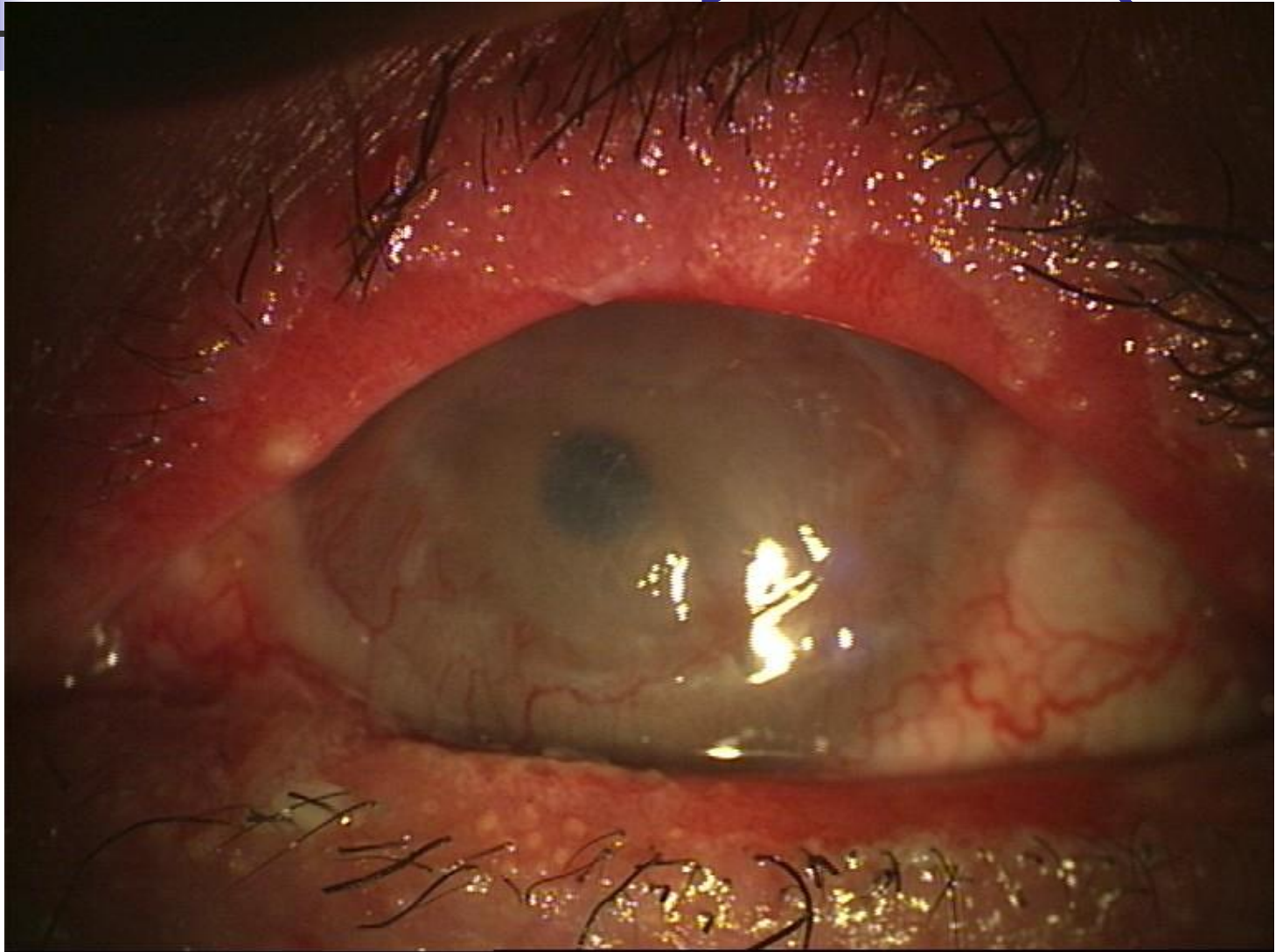

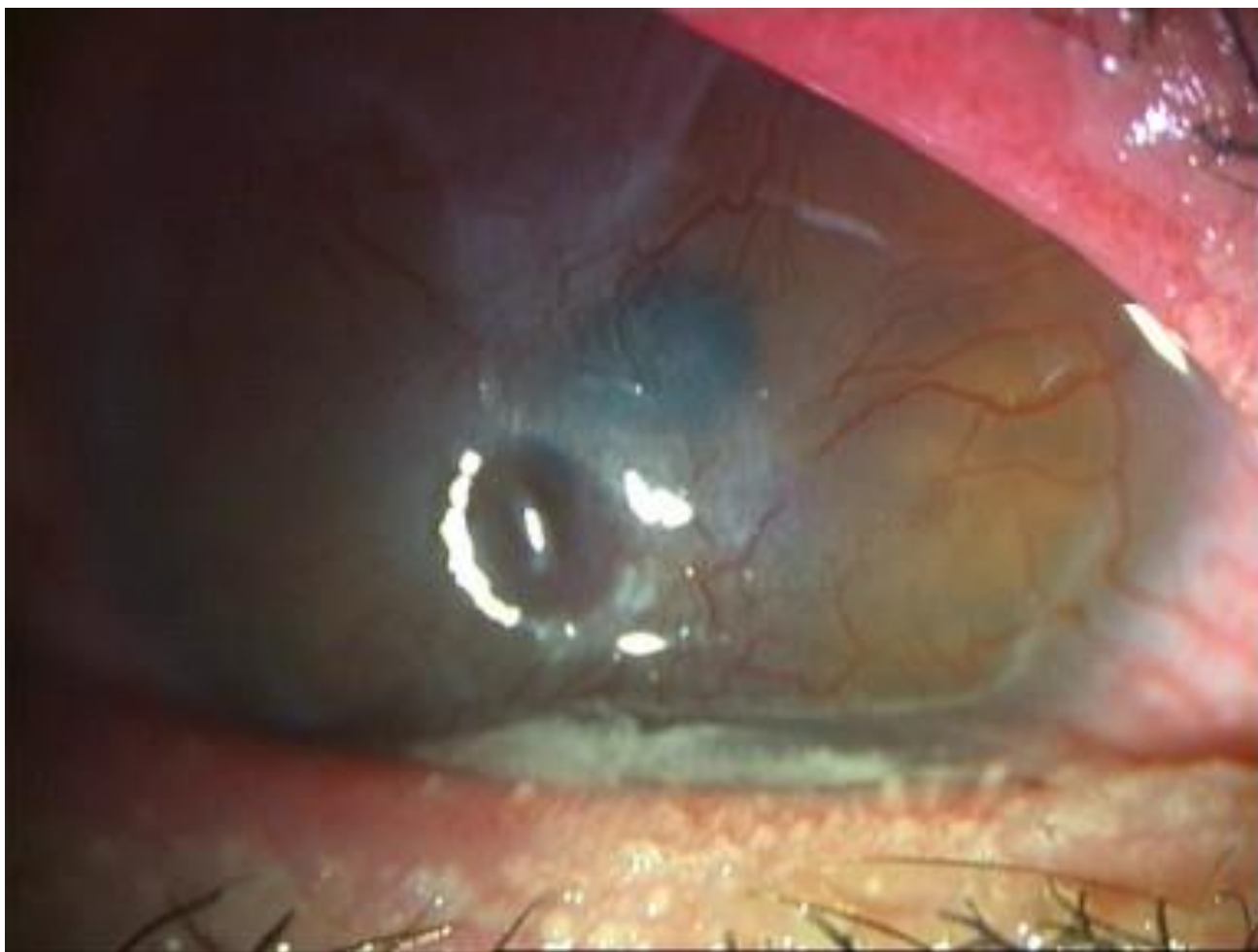

OSP

